

Horse stifle joint dissection



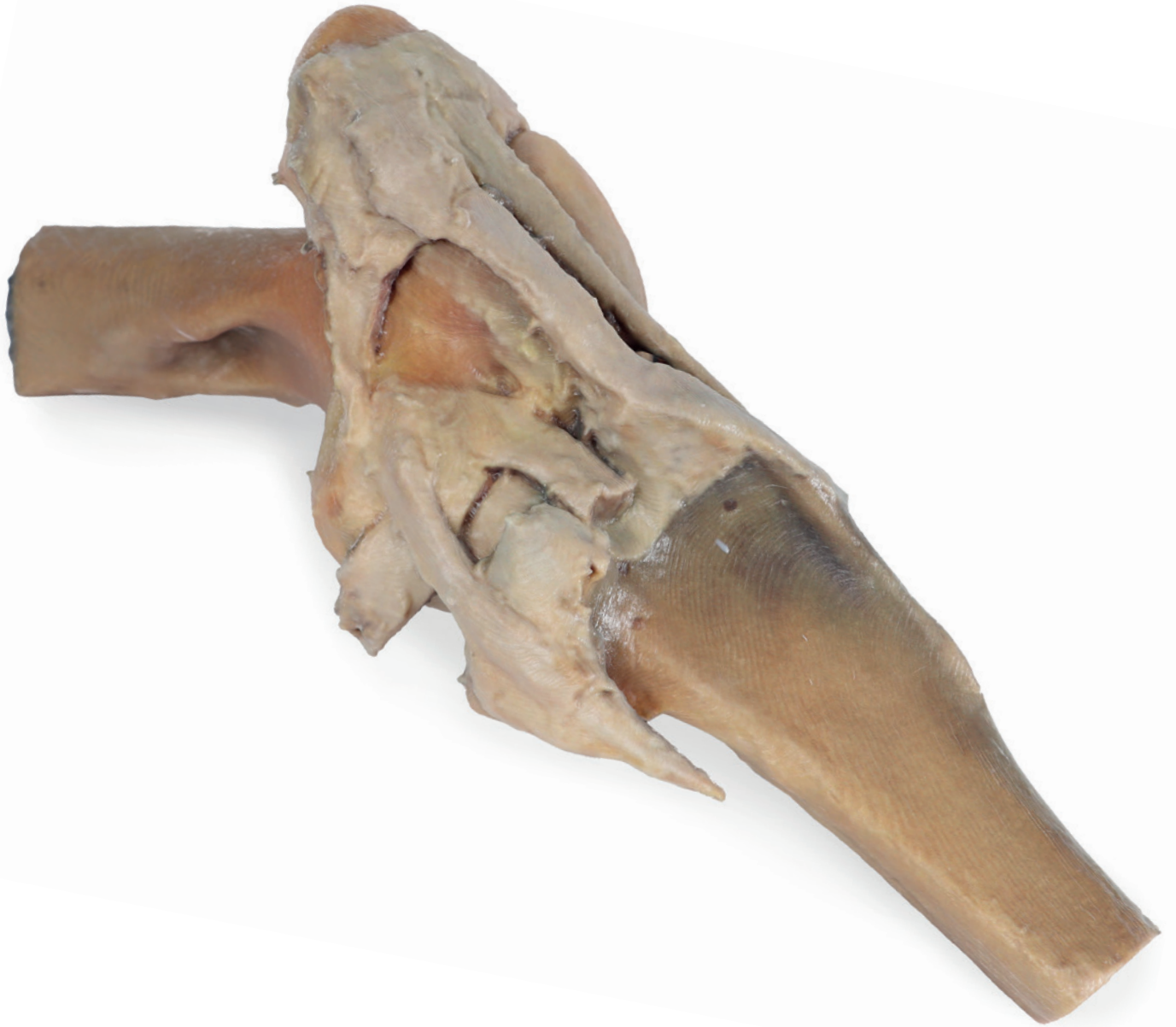

Item No. VP10015

Horse stifle joint dissection

This specimen demonstrates the ligaments of the stifle joint with the leg in extension. In the anterior view, with the patella and the three patellar ligaments.

The medial and lateral menisci, the caudal cruciate, the femoropatellar and the collateral ligaments are visible.

