

Schädelmodell 22-teilig

Skull Model, 22 part

Sprachauswahl
Choose your language

Latinum

Deutsch

Français

English

Italiano

Español

عربي

Português

Polski

Русский

Korean

日本語

ohne Text
without Text



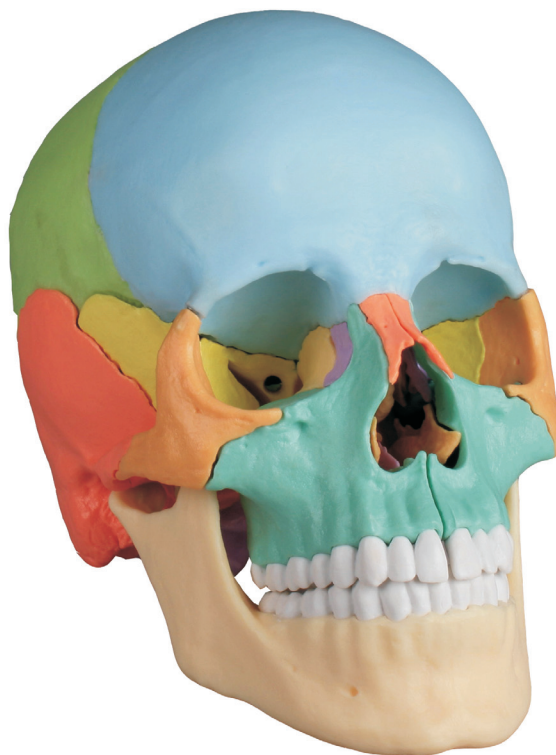

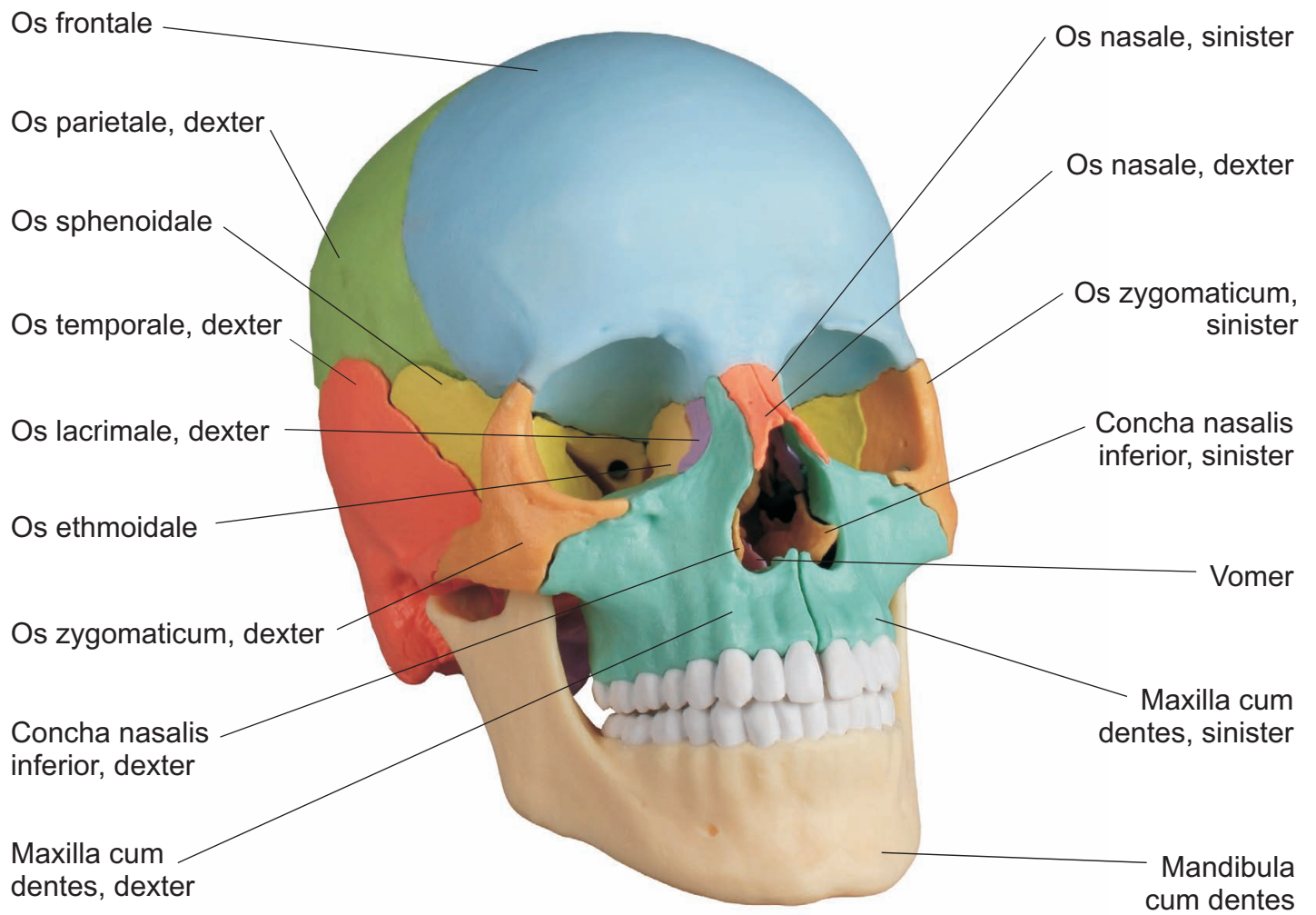

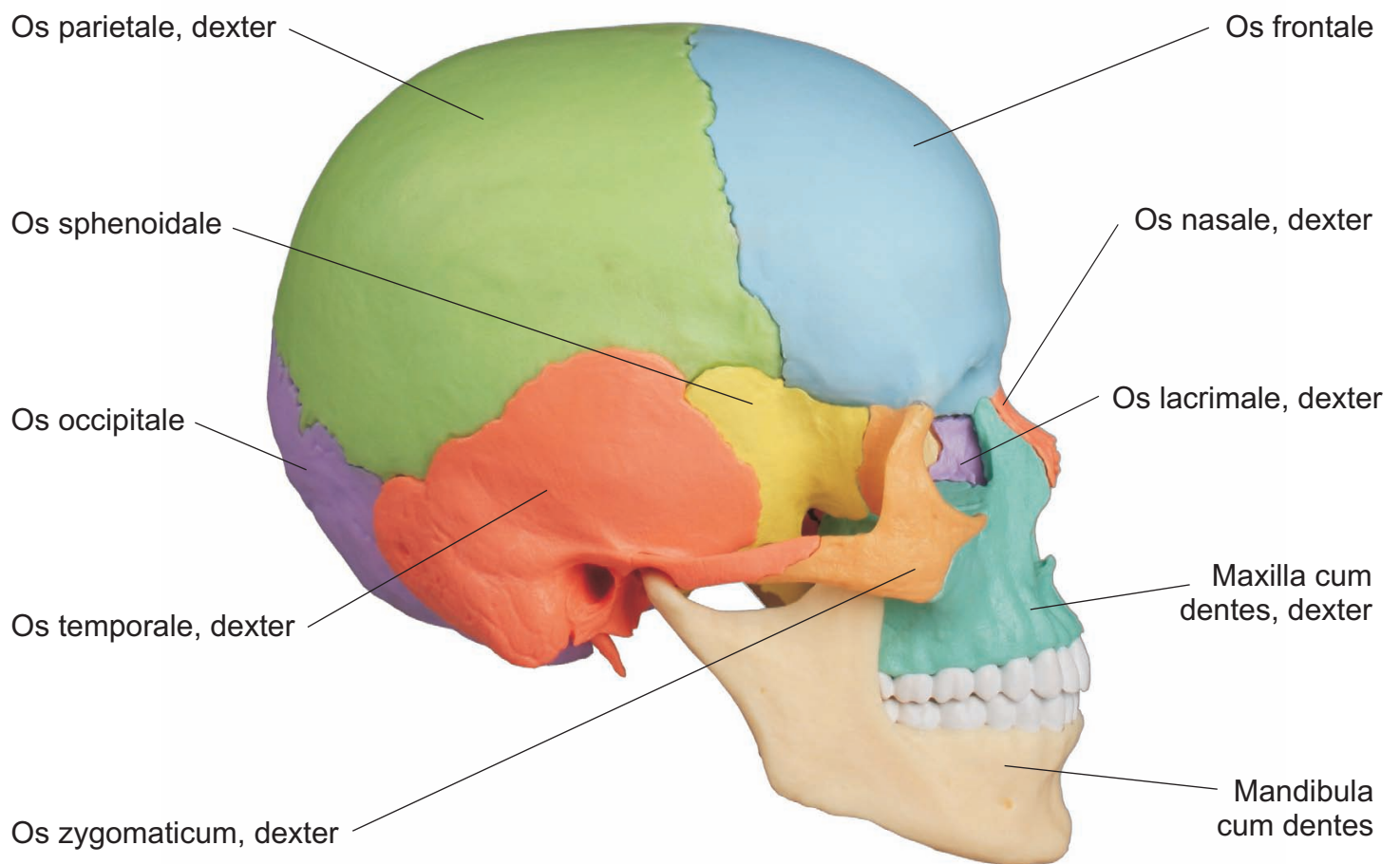

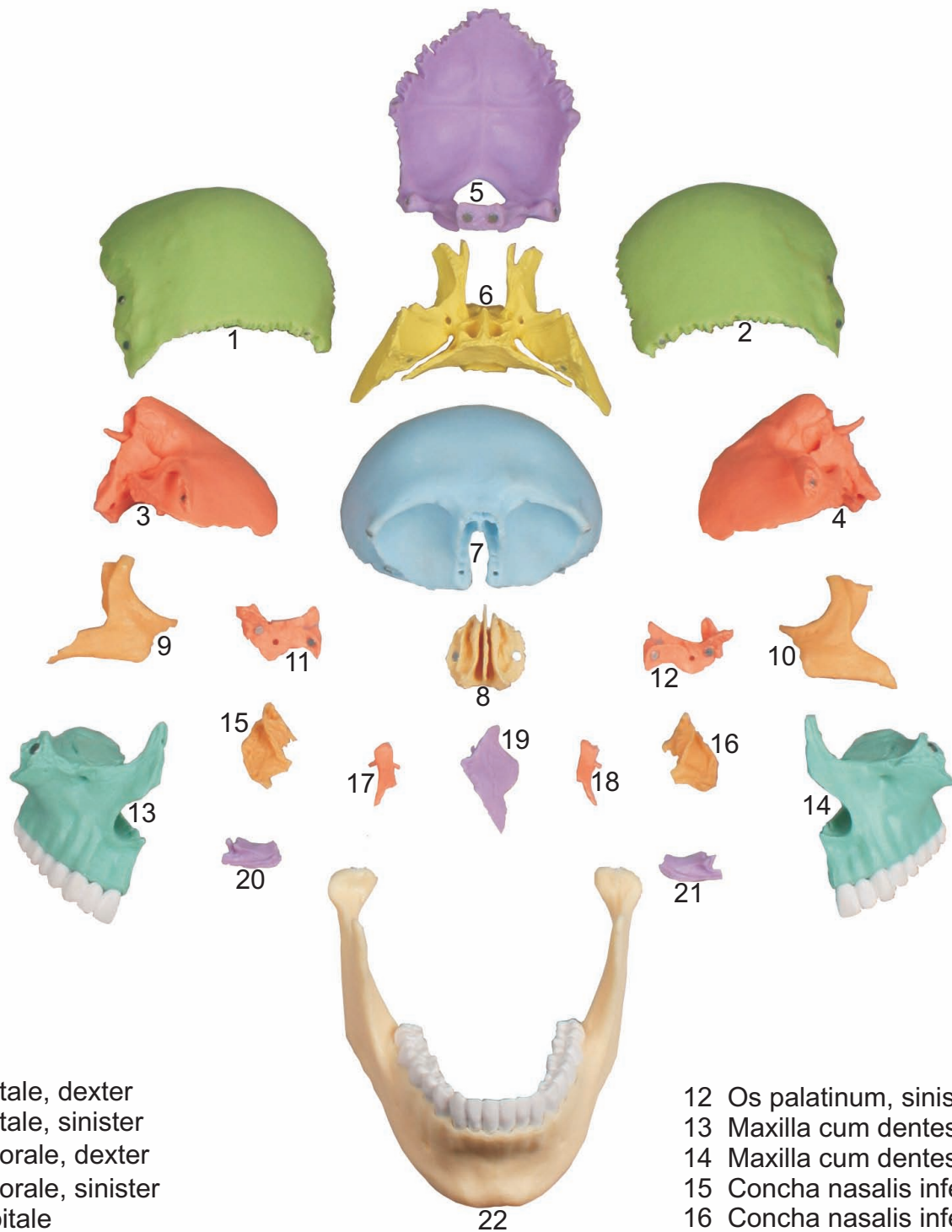

- 1 Os parietale, dexter
- 2 Os parietale, sinister
- 3 Os temporale, dexter
- 4 Os temporale, sinister
- 5 Os occipitale
- 6 Os sphenoidale
- 7 Os frontale
- 8 Os ethmoidale
- 9 Os zygomaticum, dexter
- 10 Os zygomaticum, sinister
- 11 Os palatinum, dexter

- 12 Os palatinum, sinister
- 13 Maxilla cum dentes, dexter
- 14 Maxilla cum dentes, sinister
- 15 Concha nasalis inferior, dexter
- 16 Concha nasalis inferior, sinister
- 17 Os nasale, dexter
- 18 Os nasale, sinister
- 19 Vomer
- 20 Os lacrimale, dexter
- 21 Os lacrimale, sinister
- 22 Mandibula cum dentes

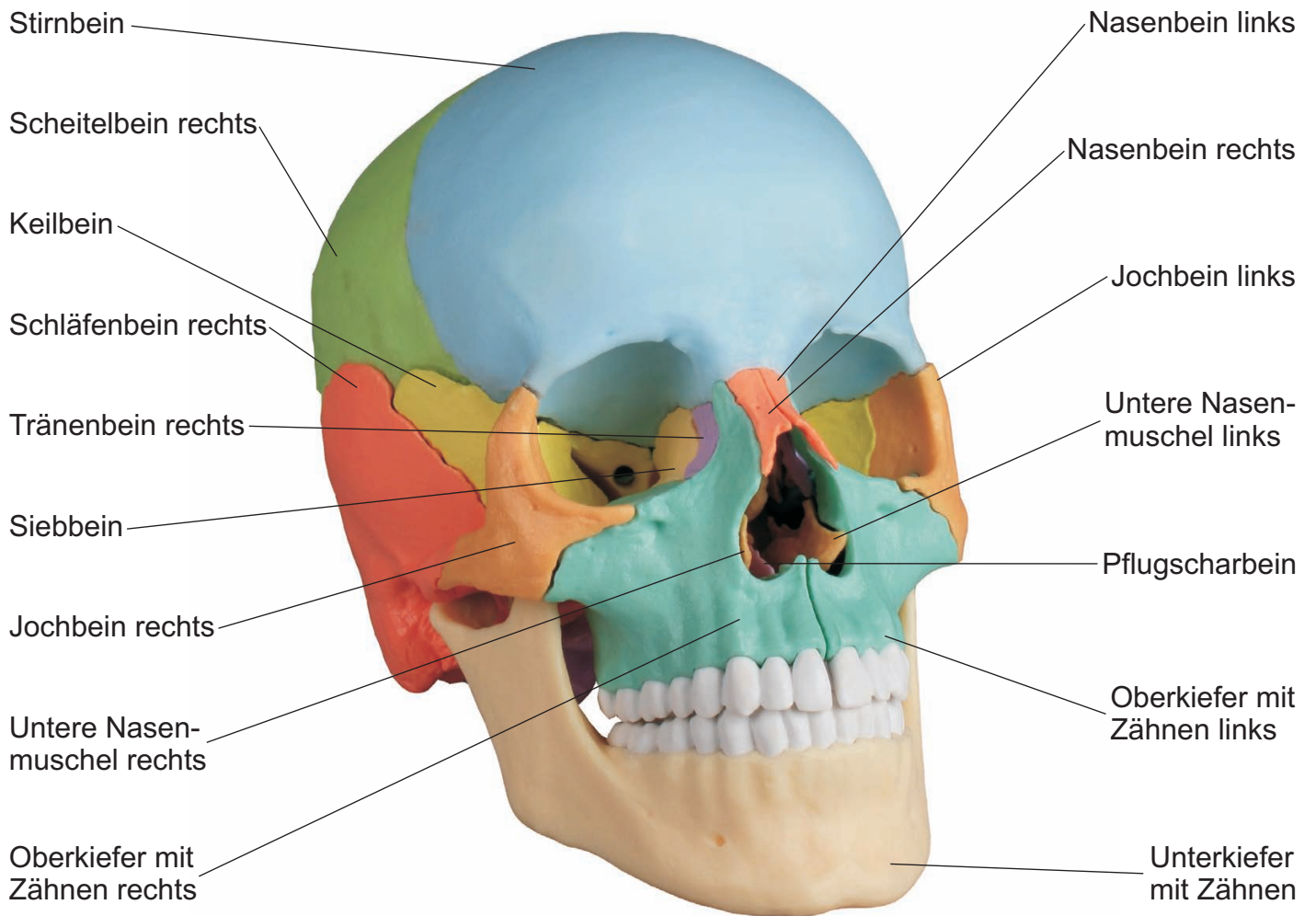

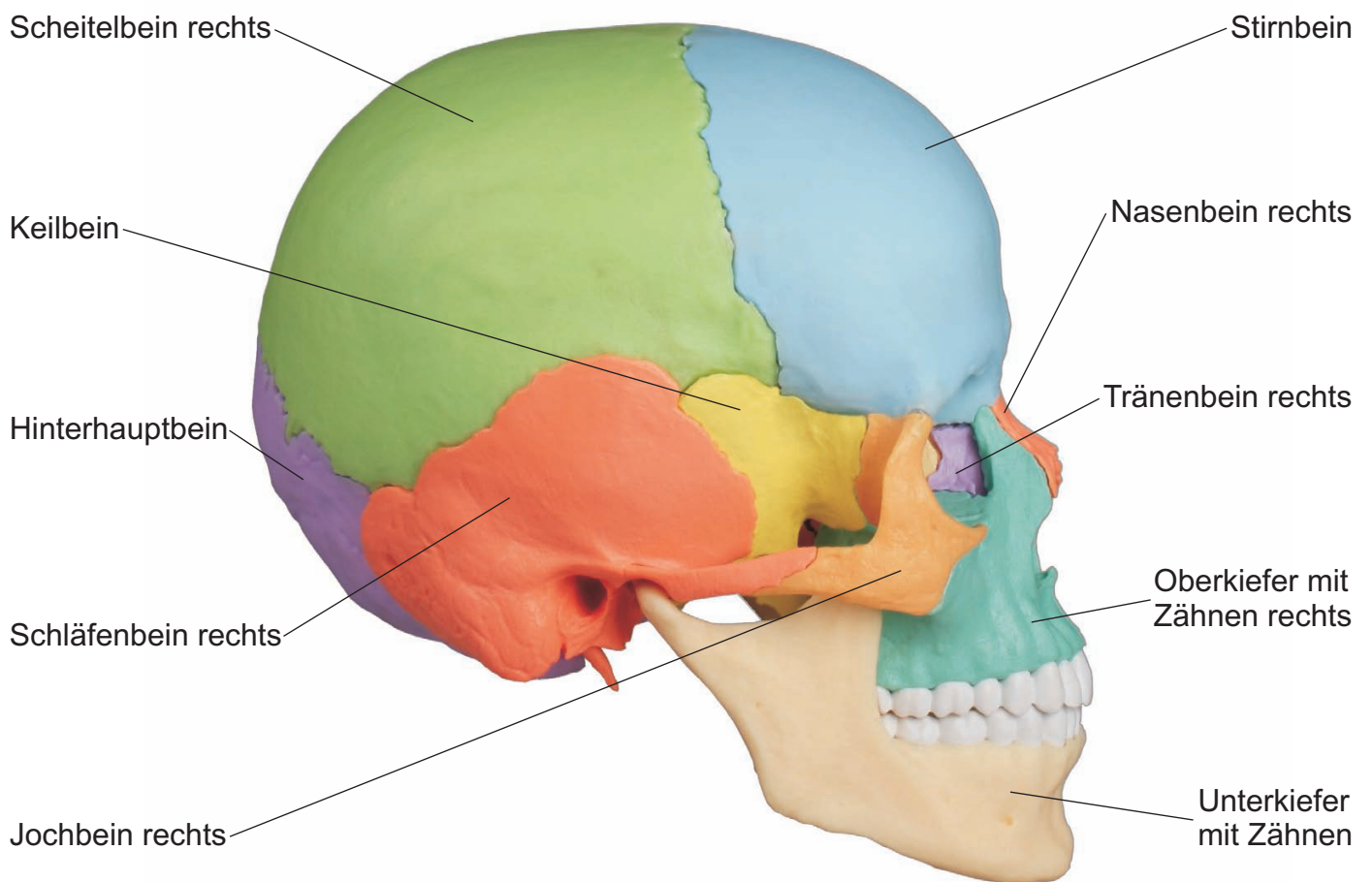

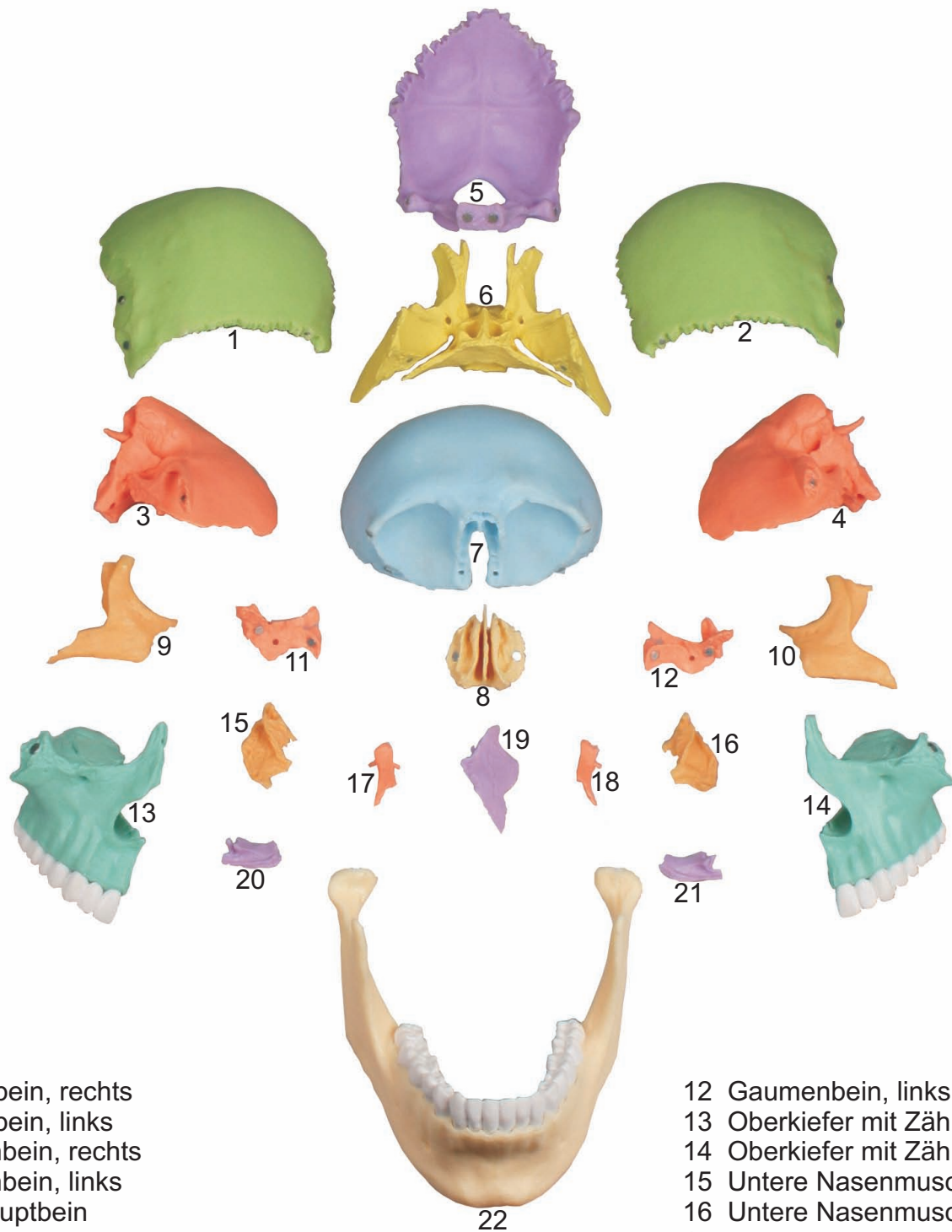

- 1 Scheitelbein, rechts
- 2 Scheitelbein, links
- 3 Schläfenbein, rechts
- 4 Schläfenbein, links
- 5 Hinterhauptbein
- 6 Keilbein
- 7 Stirnbein
- 8 Siebbein
- 9 Jochbein, rechts
- 10 Jochbein, links
- 11 Gaumenbein, rechts

- 12 Gaumenbein, links
- 13 Oberkiefer mit Zähnen, rechts
- 14 Oberkiefer mit Zähnen, links
- 15 Untere Nasenmuschel, rechts
- 16 Untere Nasenmuschel, links
- 17 Nasenbein, rechts
- 18 Nasenbein, links
- 19 Pflugscharbein
- 20 Tränenbein, rechts
- 21 Tränenbein, links
- 22 Unterkiefer mit Zähnen

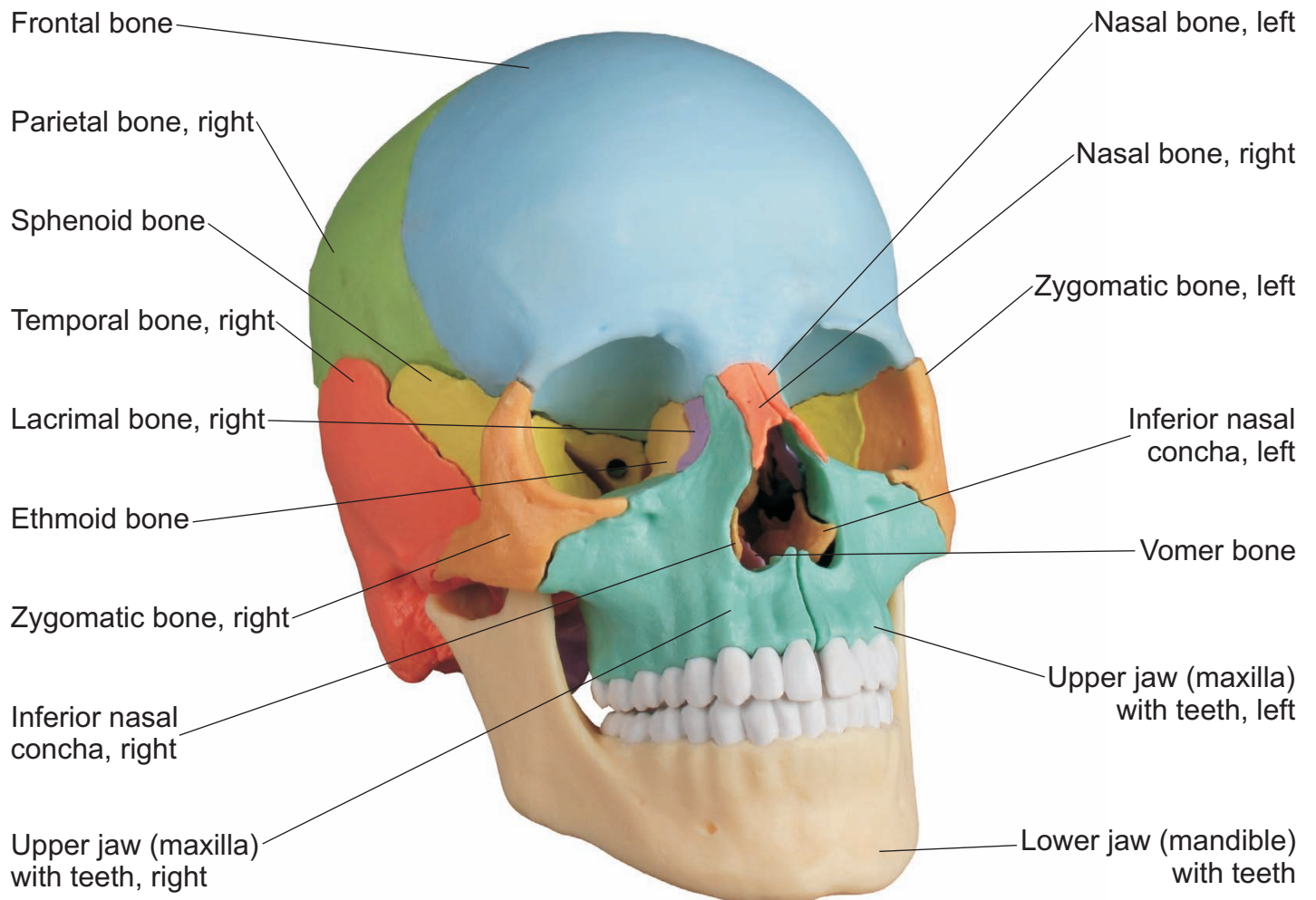

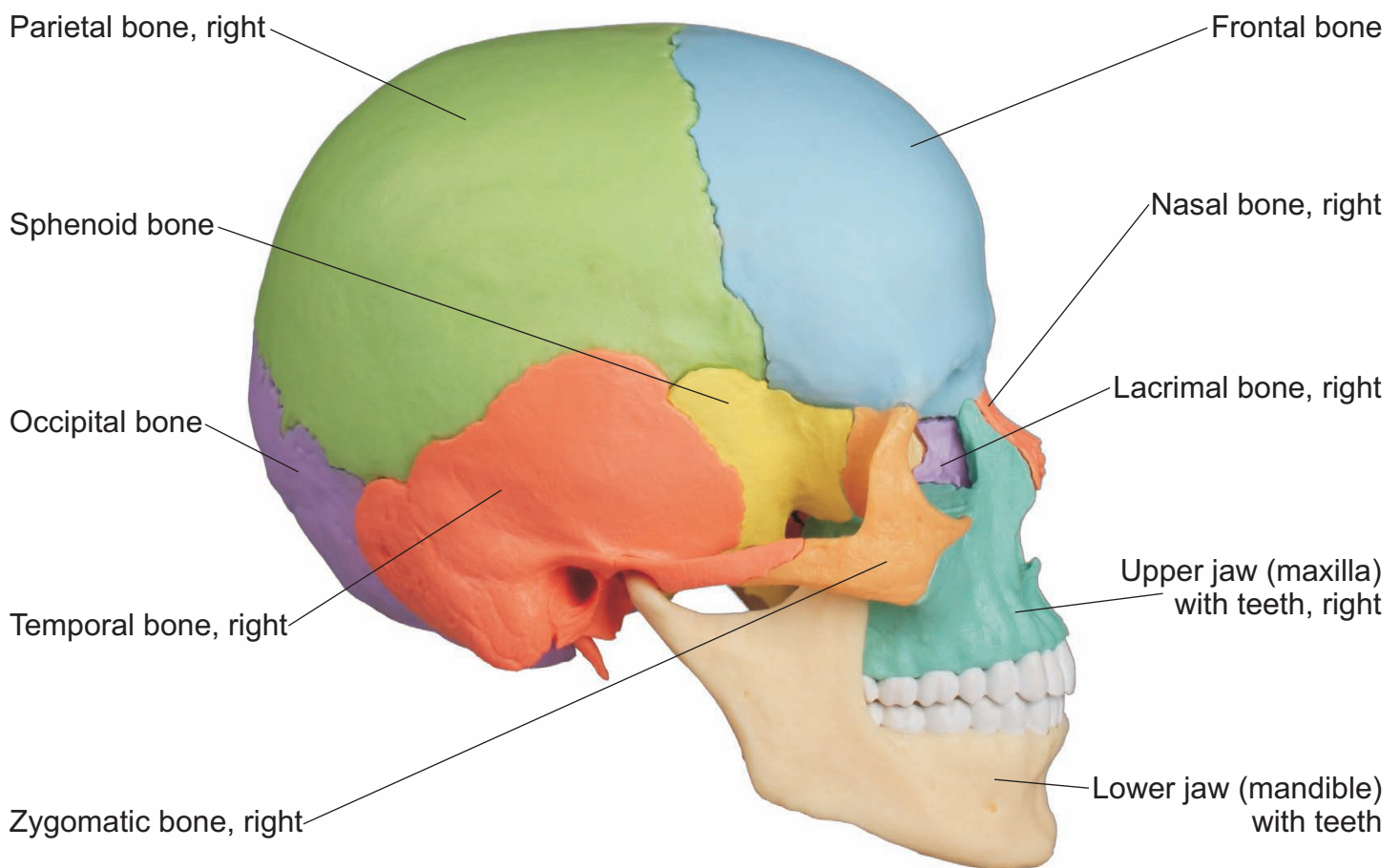

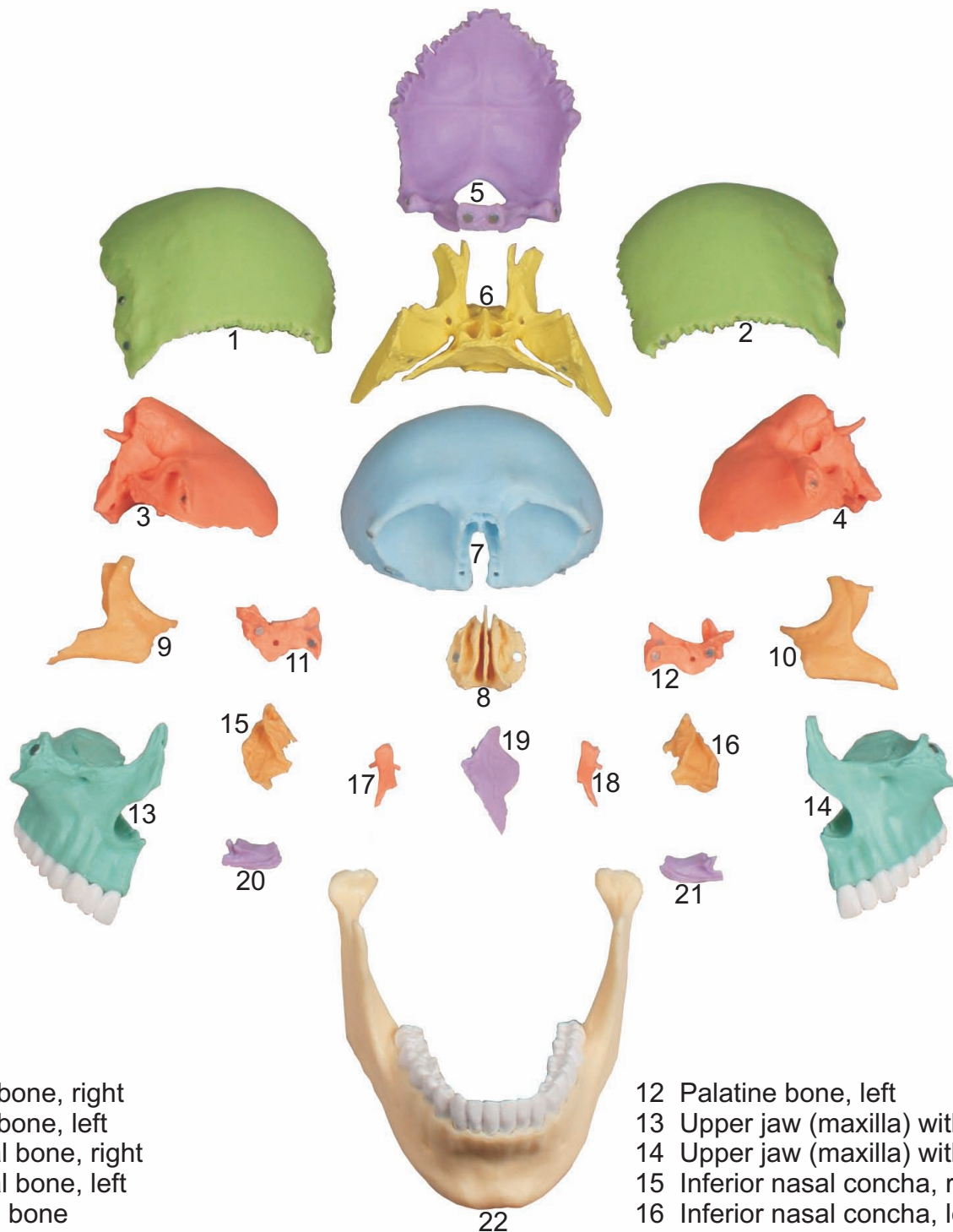

- 1 Parietal bone, right
- 2 Parietal bone, left
- 3 Temporal bone, right
- 4 Temporal bone, left
- 5 Occipital bone
- 6 Sphenoid bone
- 7 Frontal bone
- 8 Ethmoid bone
- 9 Zygomatic bone, right
- 10 Zygomatic bone, left
- 11 Palatine bone, right

- 12 Palatine bone, left
- 13 Upper jaw (maxilla) with teeth, right
- 14 Upper jaw (maxilla) with teeth, left
- 15 Inferior nasal concha, right
- 16 Inferior nasal concha, left
- 17 Nasal bone, right
- 18 Nasal bone, left
- 19 Vomer bone
- 20 Lacrimal bone, right
- 21 Lacrimal bone, left
- 22 Lower jaw (mandible) with teeth

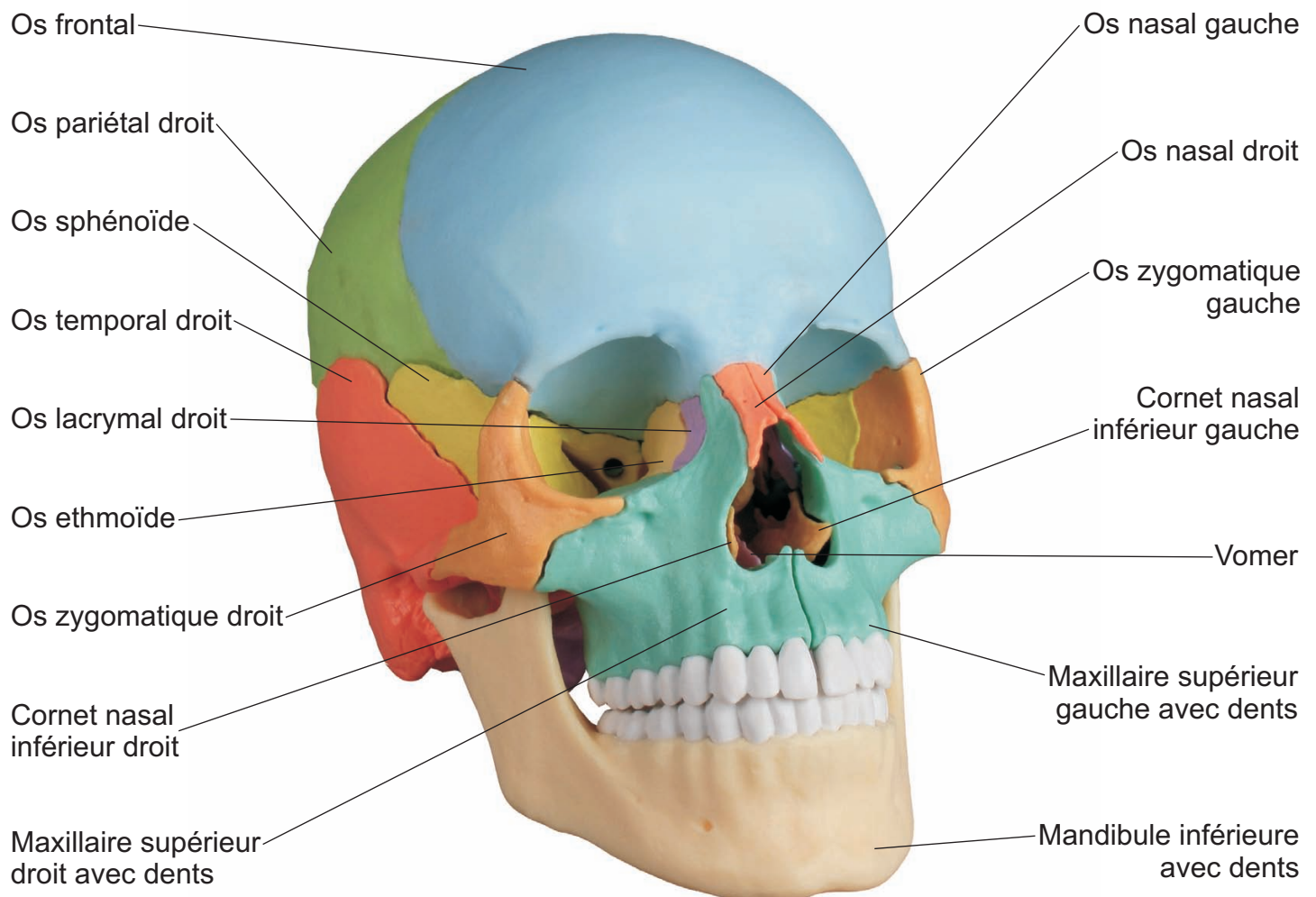

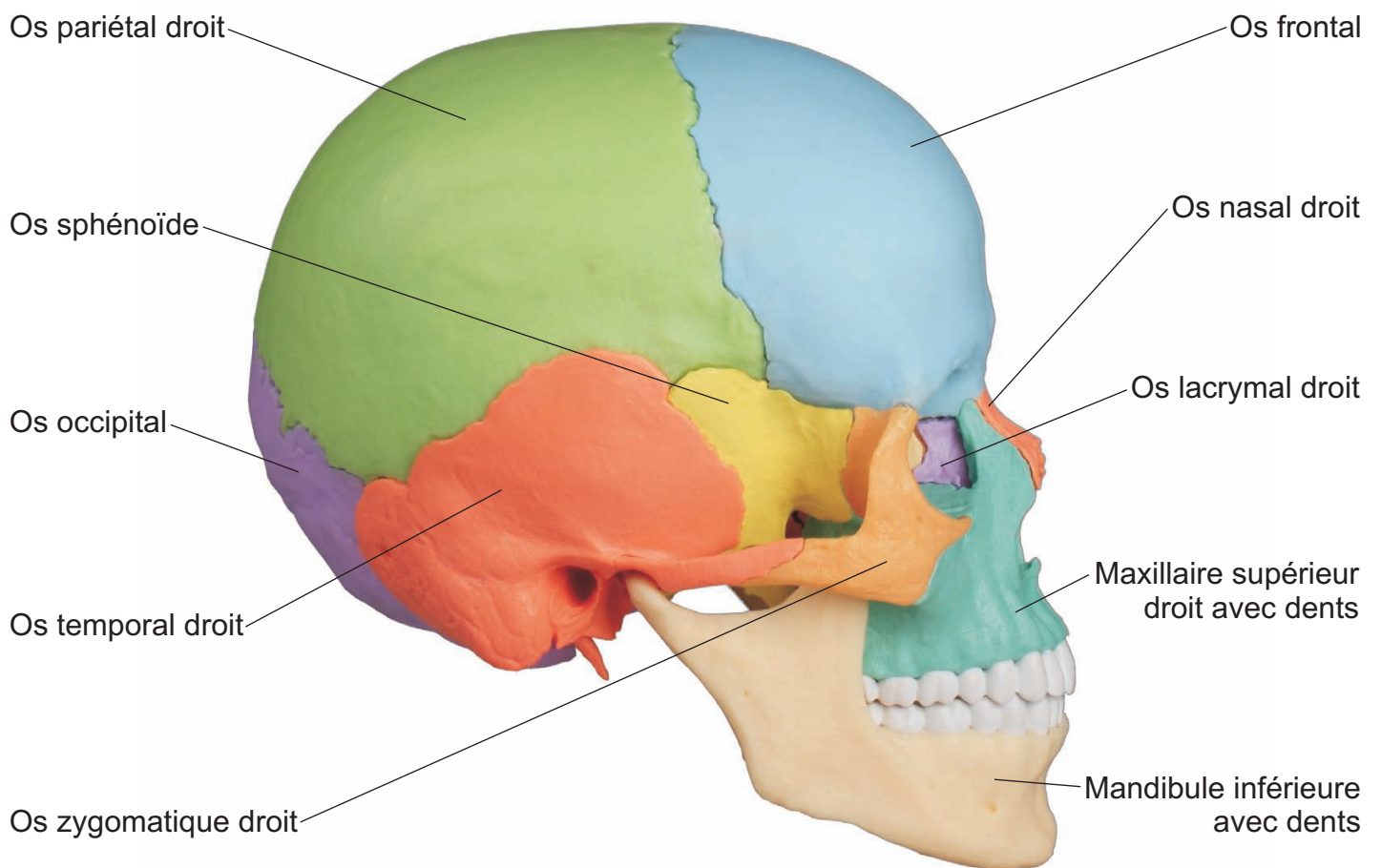

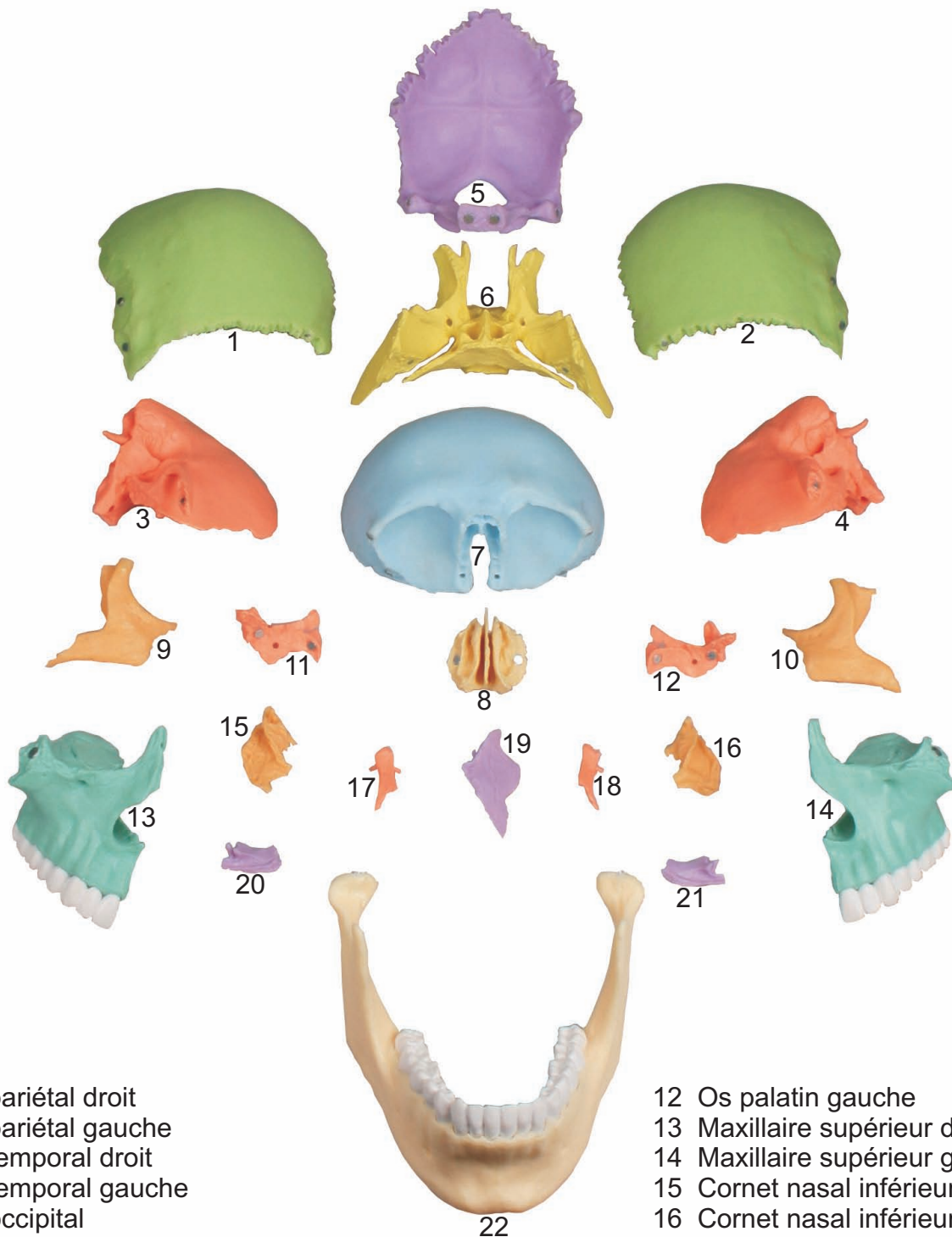

- 1 Os pariétal droit
- 2 Os pariétal gauche
- 3 Os temporal droit
- 4 Os temporal gauche
- 5 Os occipital
- 6 Os sphénoïde
- 7 Os frontal
- 8 Os ethmoïde
- 9 Os zygomatique droit
- 10 Os zygomatique gauche
- 11 Os palatin droit

- 12 Os palatin gauche
- 13 Maxillaire supérieur droit avec dents
- 14 Maxillaire supérieur gauche avec dents
- 15 Cornet nasal inférieur droit
- 16 Cornet nasal inférieur gauche
- 17 Os nasal droit
- 18 Os nasal gauche
- 19 Vomer
- 20 Os lacrymal droit
- 21 Os lacrymal gauche
- 22 Mandibule inférieure avec dents

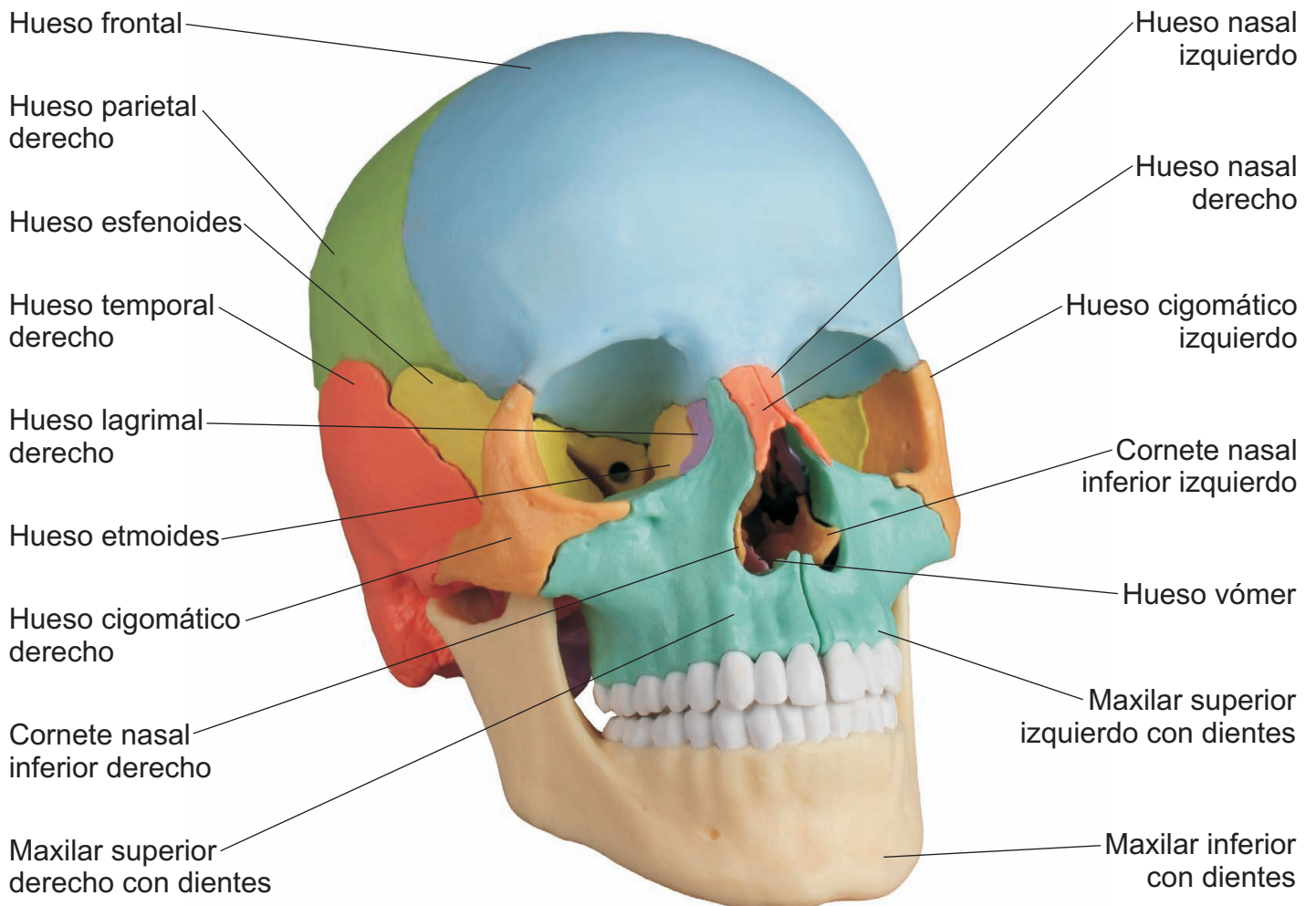

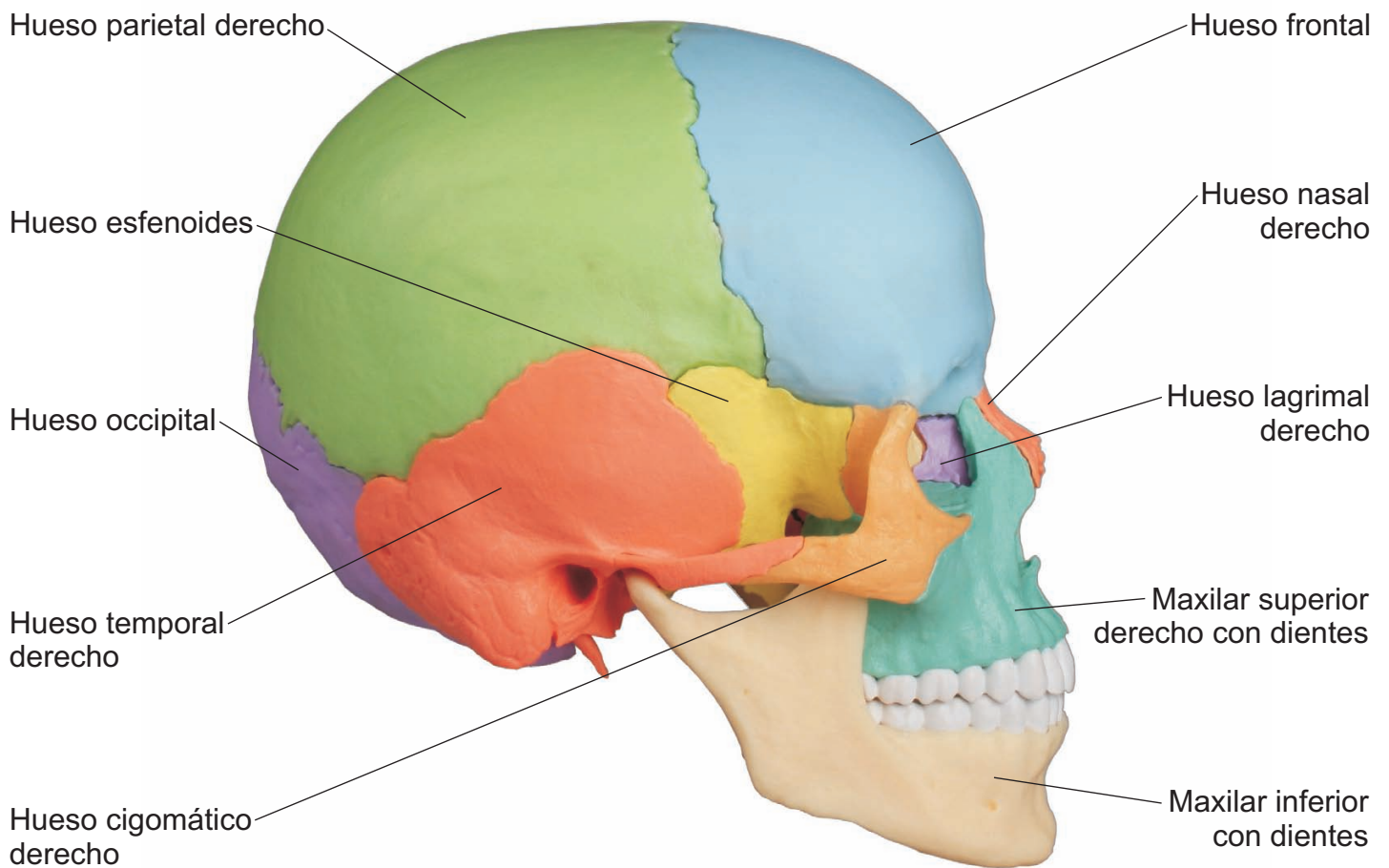

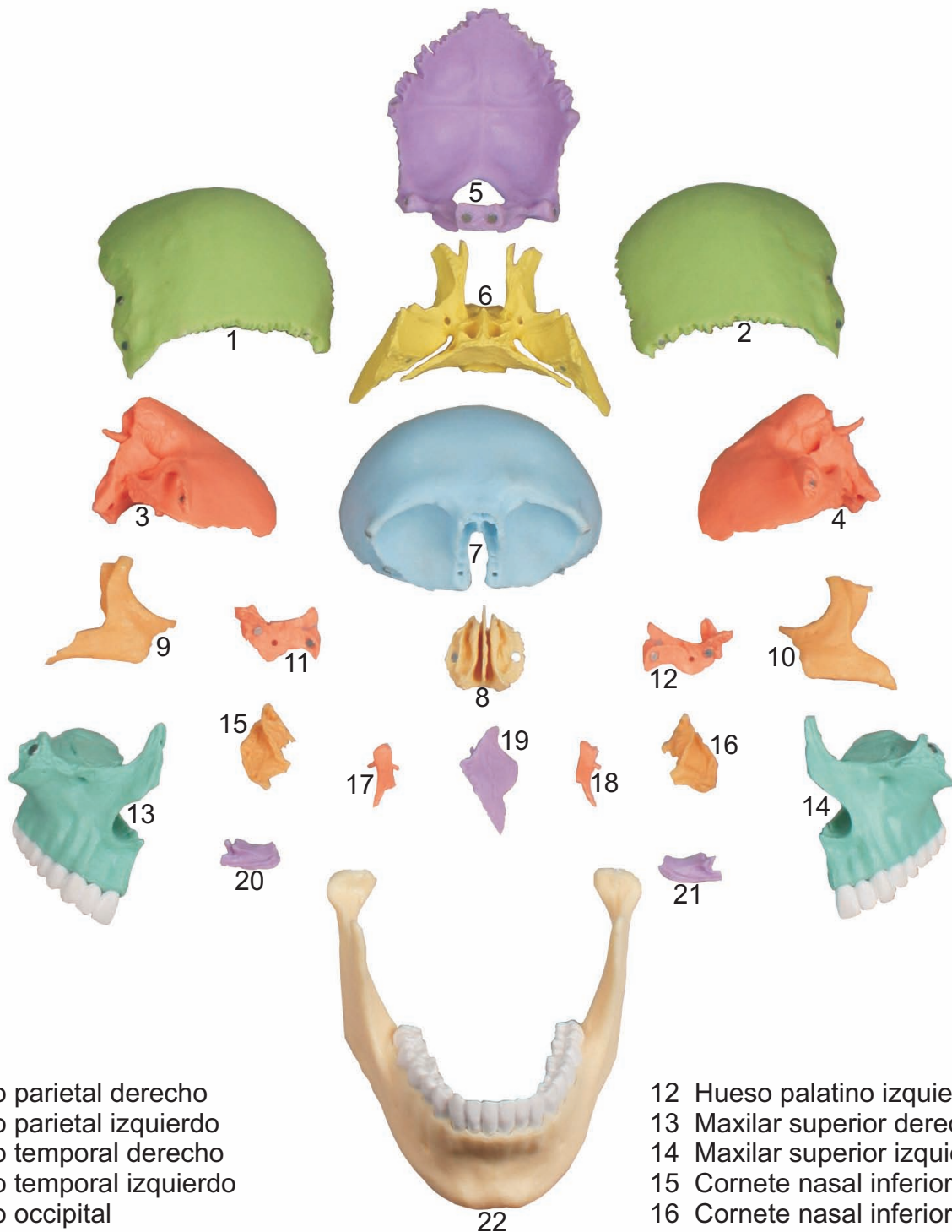

- 1 Hueso parietal derecho
- 2 Hueso parietal izquierdo
- 3 Hueso temporal derecho
- 4 Hueso temporal izquierdo
- 5 Hueso occipital
- 6 Hueso esfenoides
- 7 Hueso frontal
- 8 Hueso etmoides
- 9 Hueso cigomático derecho
- 10 Hueso cigomático izquierdo
- 11 Hueso palatino derecho

- 12 Hueso palatino izquierdo
- 13 Maxilar superior derecho con dientes
- 14 Maxilar superior izquierdo con dientes
- 15 Cornete nasal inferior derecho
- 16 Cornete nasal inferior izquierdo
- 17 Hueso nasal derecho
- 18 Hueso nasal izquierdo
- 19 Hueso vómer
- 20 Hueso lagrimal derecho
- 21 Hueso lagrimal izquierdo
- 22 Maxilar inferior con dientes

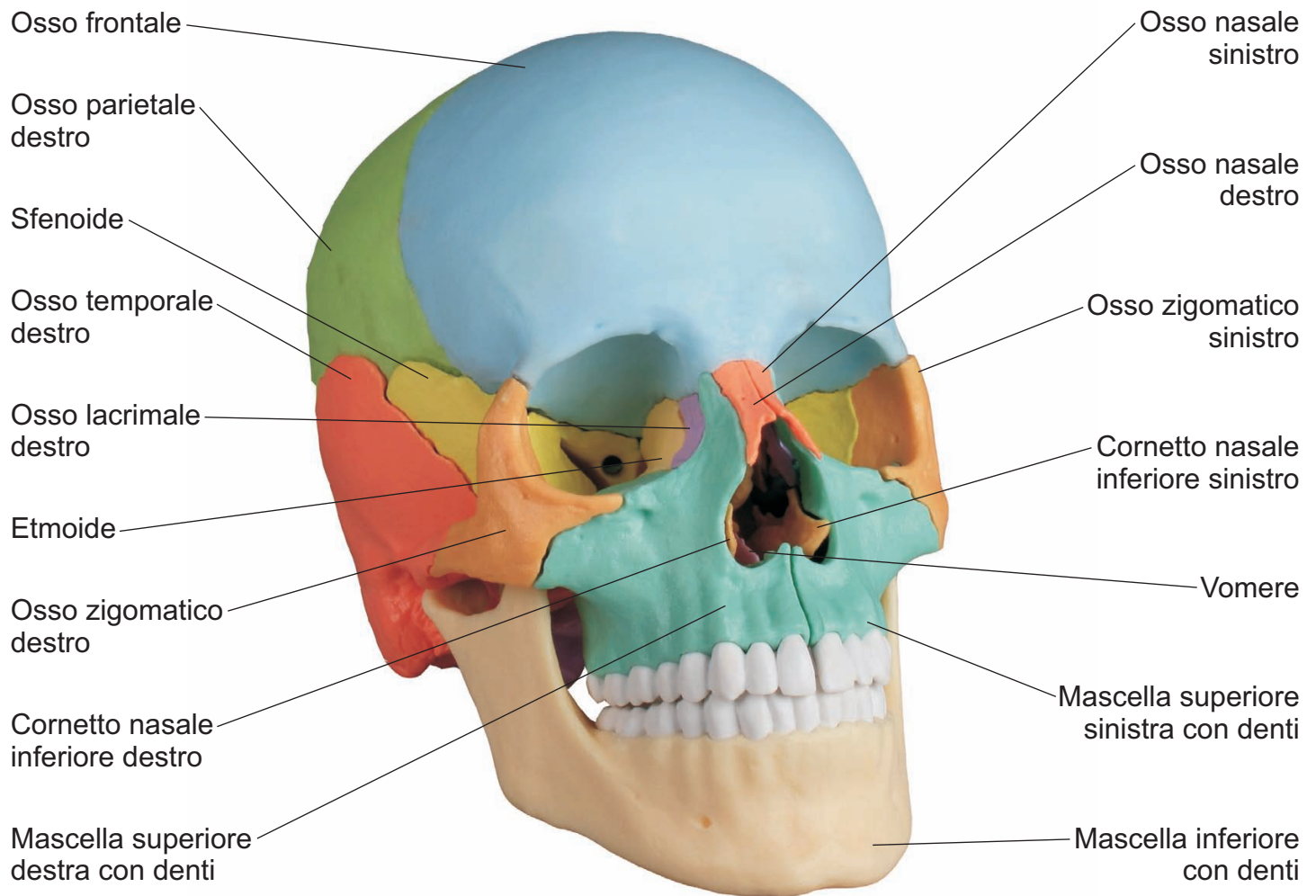

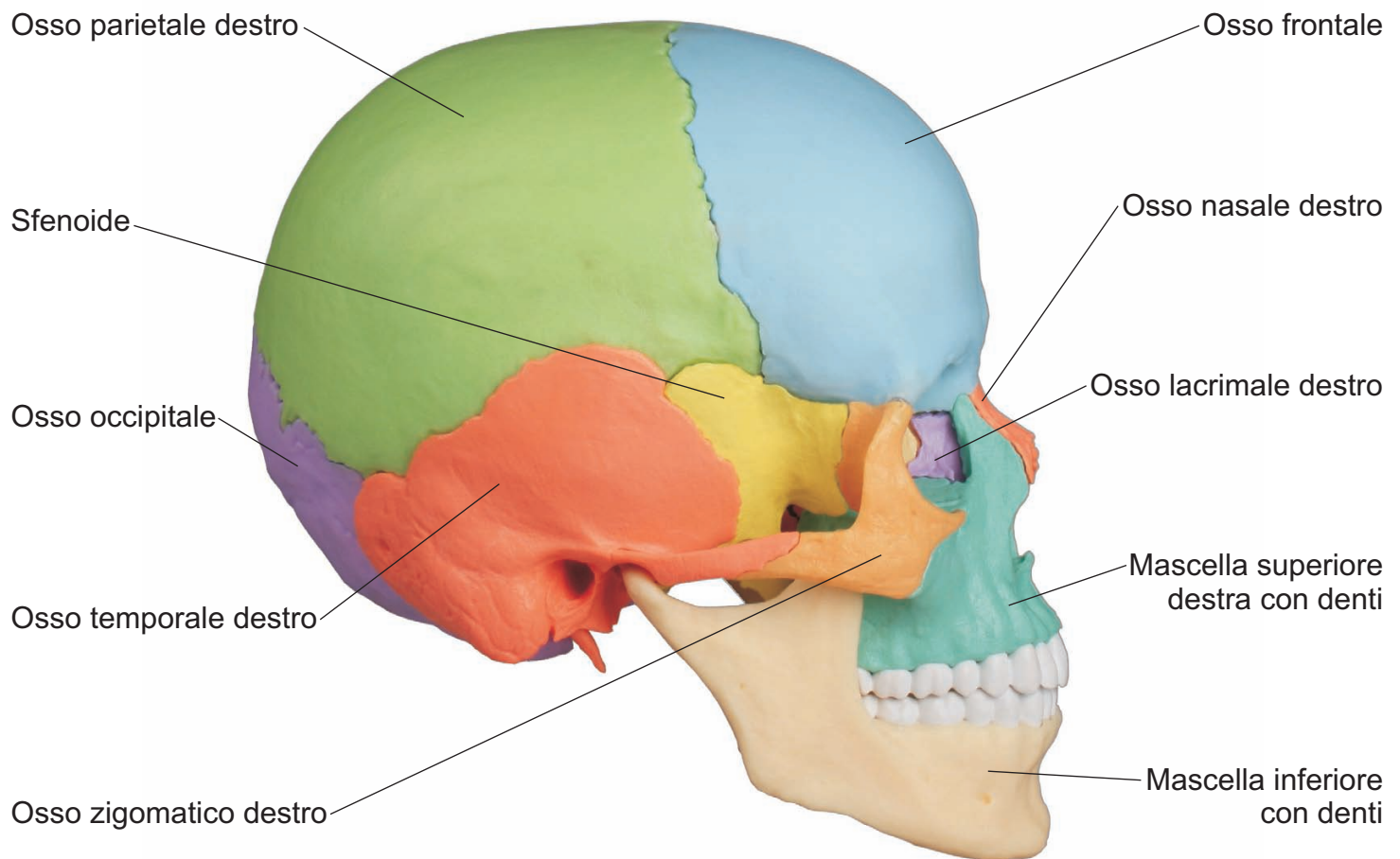

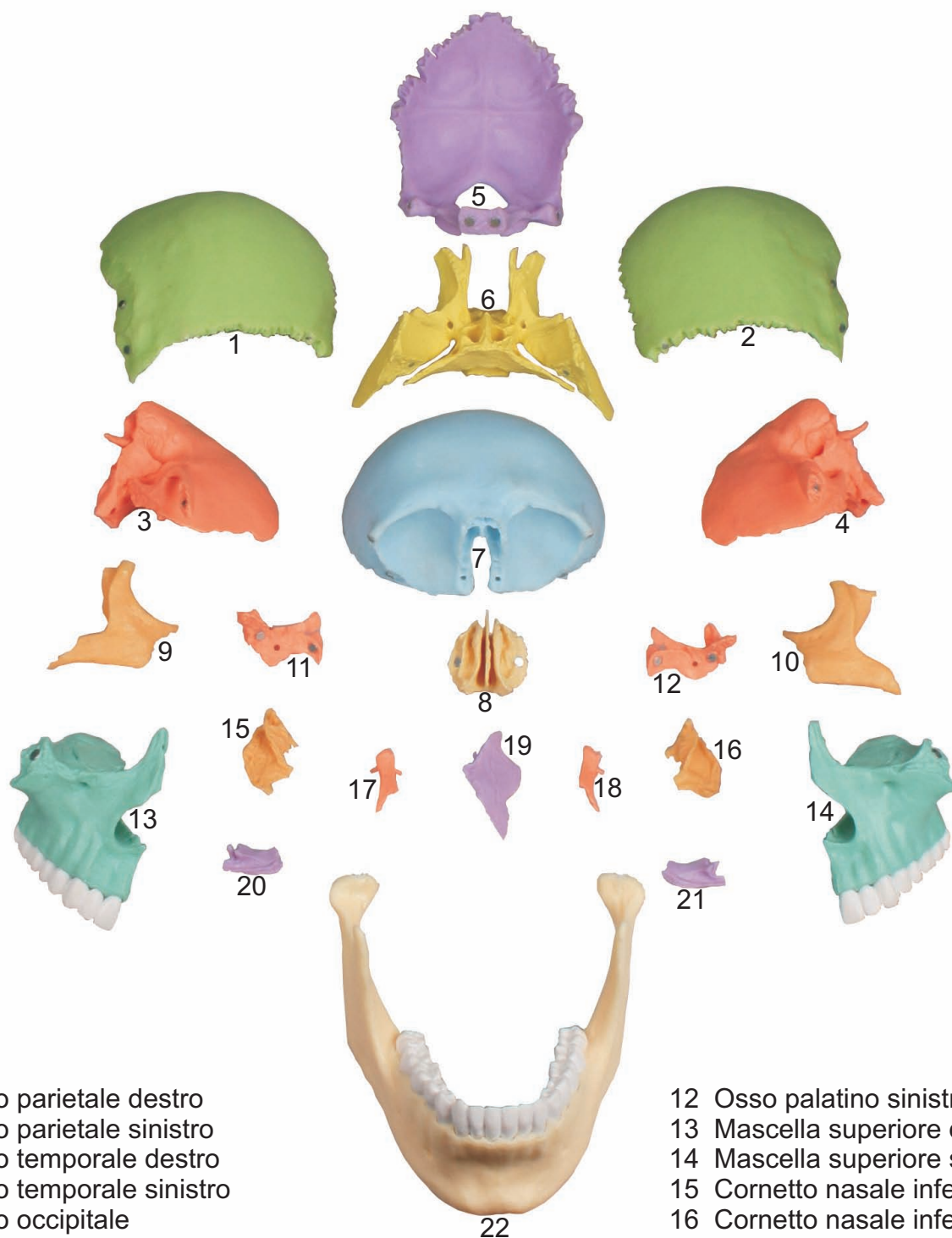

- 1 Osso parietale destro
- 2 Osso parietale sinistro
- 3 Osso temporale destro
- 4 Osso temporale sinistro
- 5 Osso occipitale
- 6 Sferoide
- 7 Osso frontale
- 8 Etmotide
- 9 Osso zigomatico destro
- 10 Osso zigomatico sinistro
- 11 Osso palatino destro

- 12 Osso palatino sinistro
- 13 Mascella superiore destra con denti
- 14 Mascella superiore sinistra con denti
- 15 Cornetto nasale inferiore destro
- 16 Cornetto nasale inferiore sinistro
- 17 Osso nasale destro
- 18 Osso nasale sinistro
- 19 Vomere
- 20 Osso lacrimale destro
- 21 Osso lacrimale sinistro
- 22 Mascella inferiore con denti

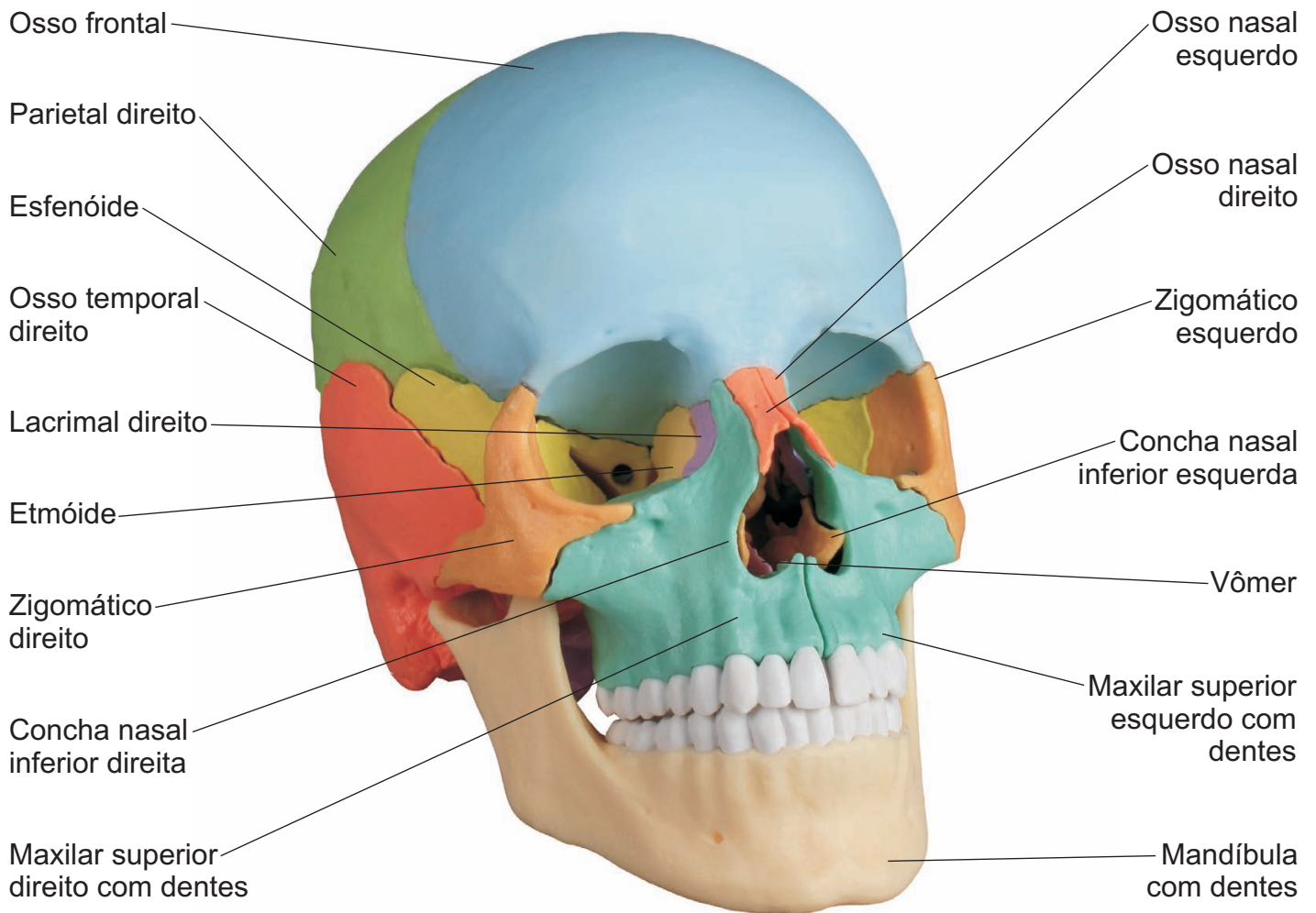

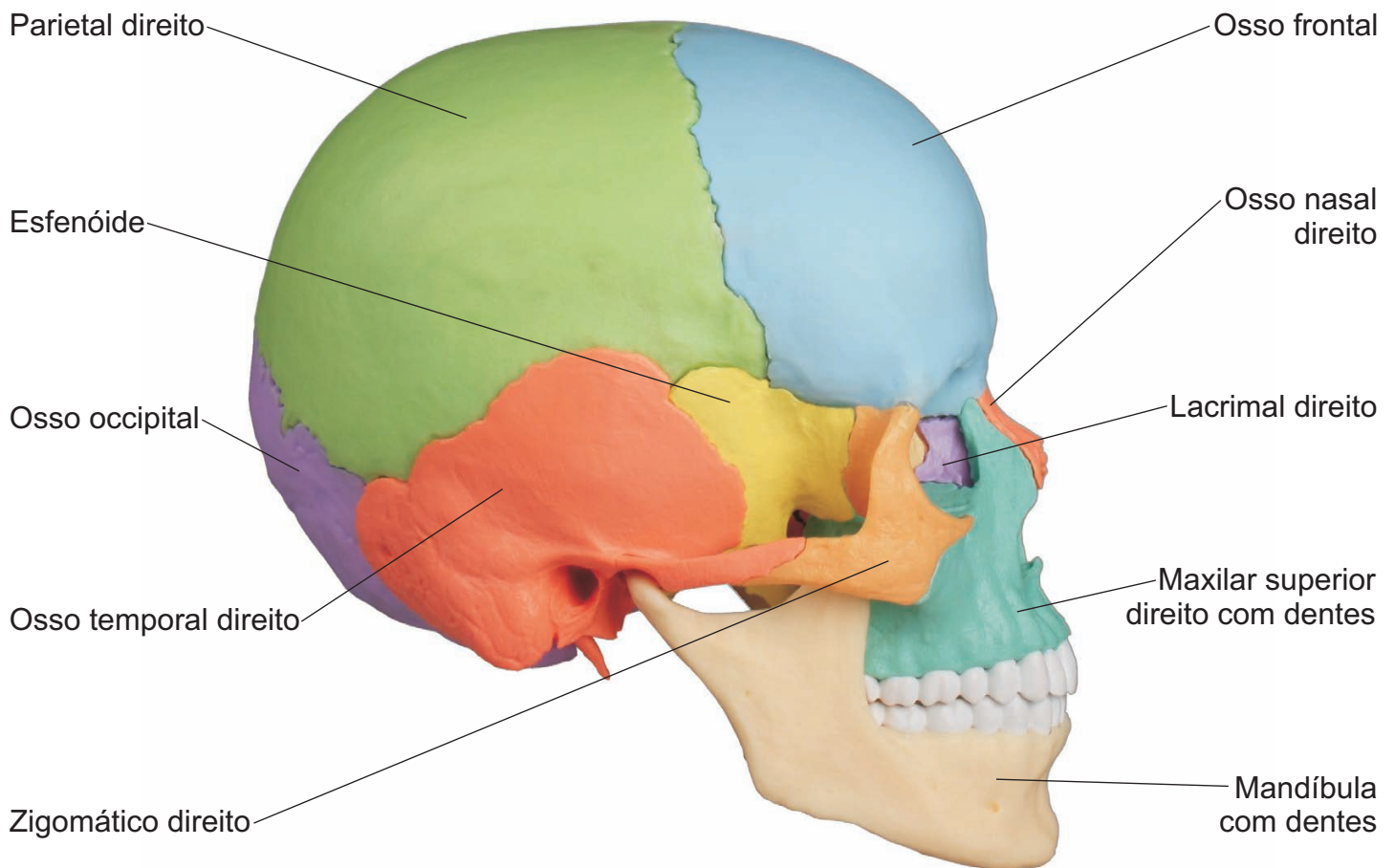

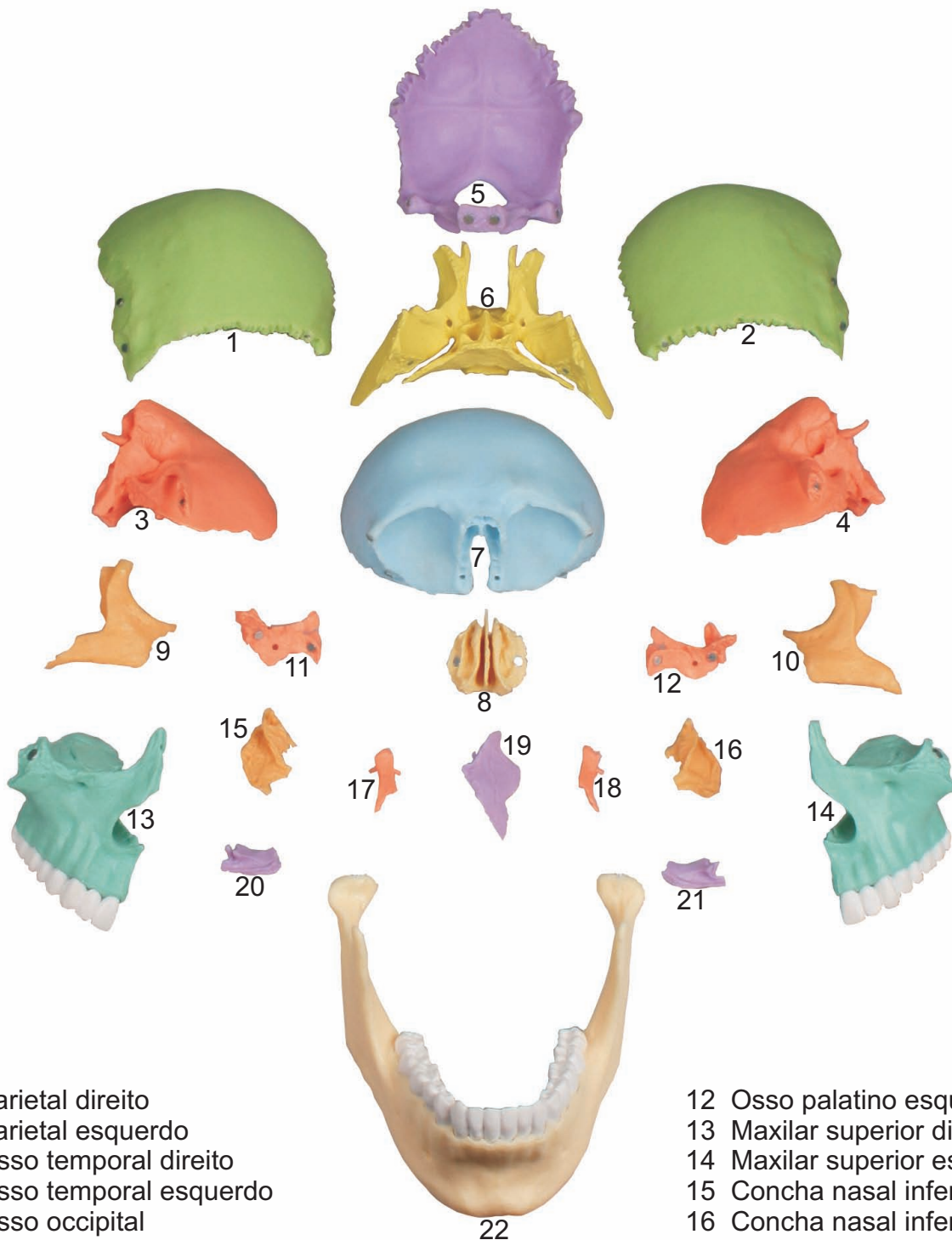

- 1 Parietal direito
- 2 Parietal esquerdo
- 3 Osso temporal direito
- 4 Osso temporal esquerdo
- 5 Osso occipital
- 6 Esfenóide
- 7 Osso frontal
- 8 Etmóide
- 9 Zigomático direito
- 10 Zigomático esquerdo
- 11 Osso palatino direito

- 12 Osso palatino esquerdo
- 13 Maxilar superior direito com dentes
- 14 Maxilar superior esquerdo com dentes
- 15 Concha nasal inferior direita
- 16 Concha nasal inferior esquerda
- 17 Osso nasal direito
- 18 Osso nasal esquerdo
- 19 Vômer
- 20 Lacrimal direito
- 21 Lacrimal esquerdo
- 22 Mandíbula com dentes

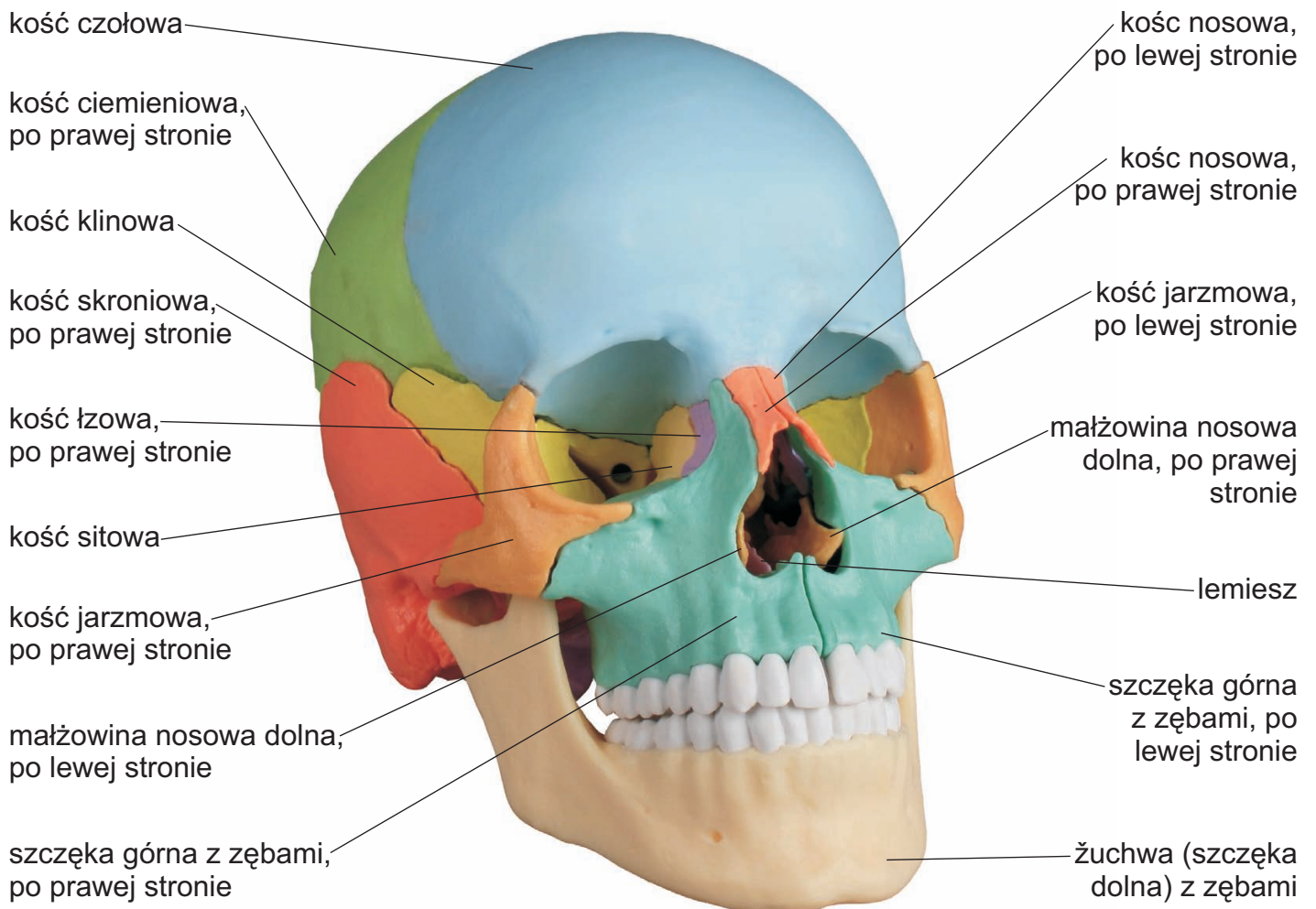

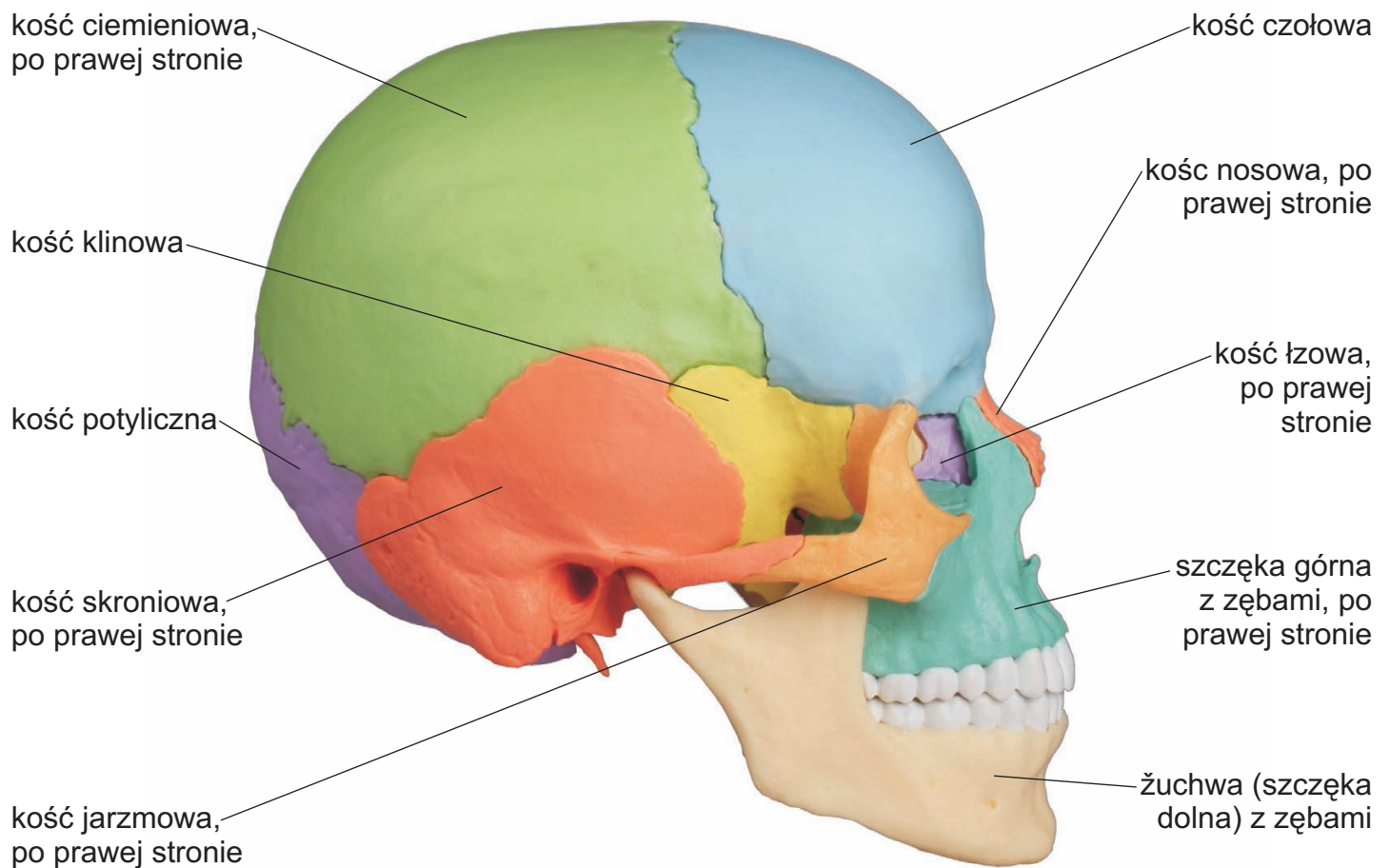

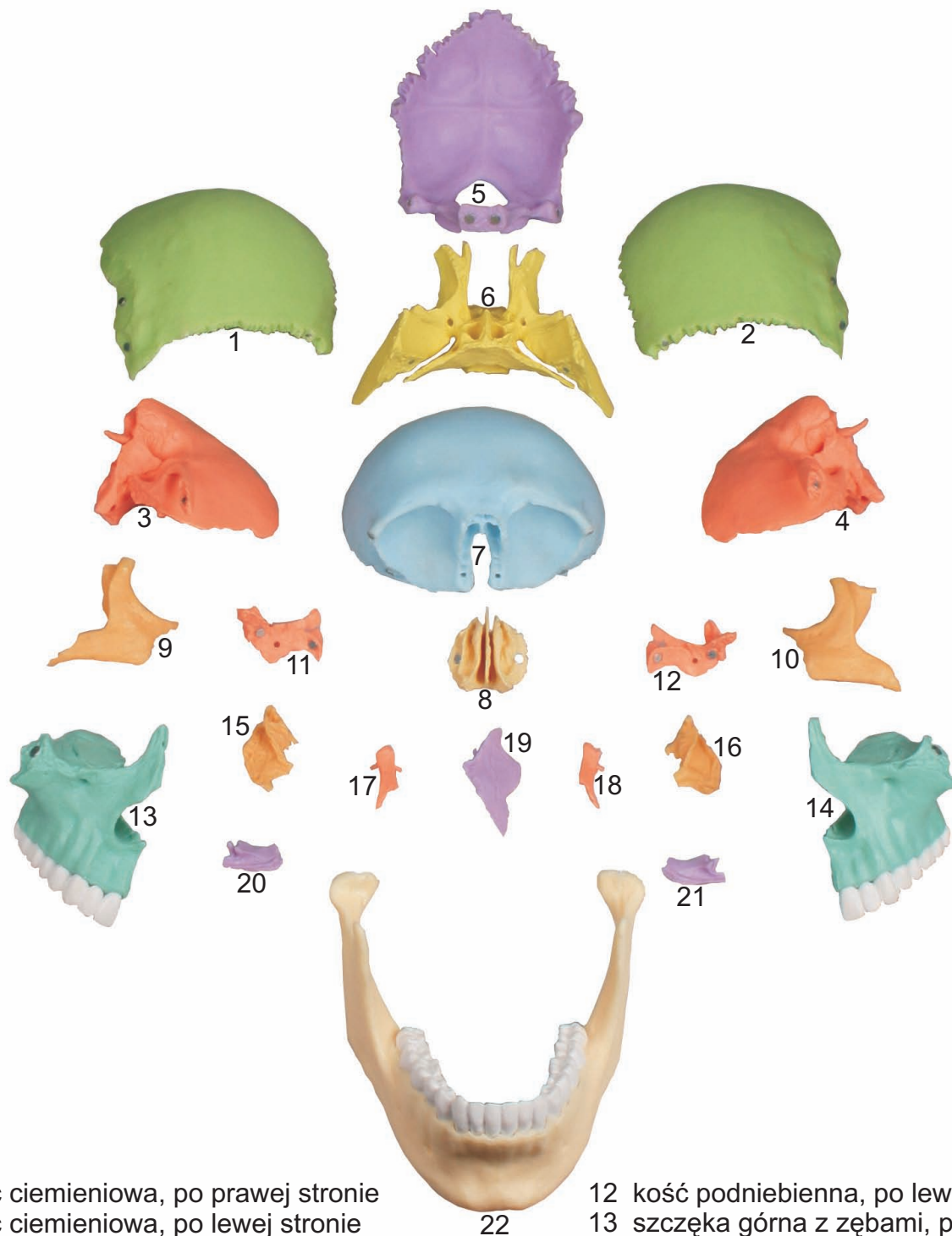

- 1 kość ciemieniowa, po prawej stronie
- 2 kość ciemieniowa, po lewej stronie
- 3 kość skroniowa, po prawej stronie
- 4 kość skroniowa, po lewej stronie
- 5 kość potyliczna
- 6 kość klinowa
- 7 kość czołowa
- 8 kość sitowa
- 9 kość jarzmowa, po prawej stronie
- 10 kość jarzmowa, po lewej stronie
- 11 kość podniebienna, po prawej stronie

- 12 kość podniebienna, po lewej stronie
- 13 szczeka górna z zębami, po prawej stronie
- 14 szczeka górna z zębami, po lewej stronie
- 15 małżowina nosowa dolna, po lewej stronie
- 16 małżowina nosowa dolna, po prawej stronie
- 17 kość nosowa, po prawej stronie
- 18 kość nosowa, po lewej stronie
- 19 lemiesz
- 20 kość łzowa, po prawej stronie
- 21 kość łzowa, po lewej stronie
- 22 żuchwa (szczeka dolna) z zębami

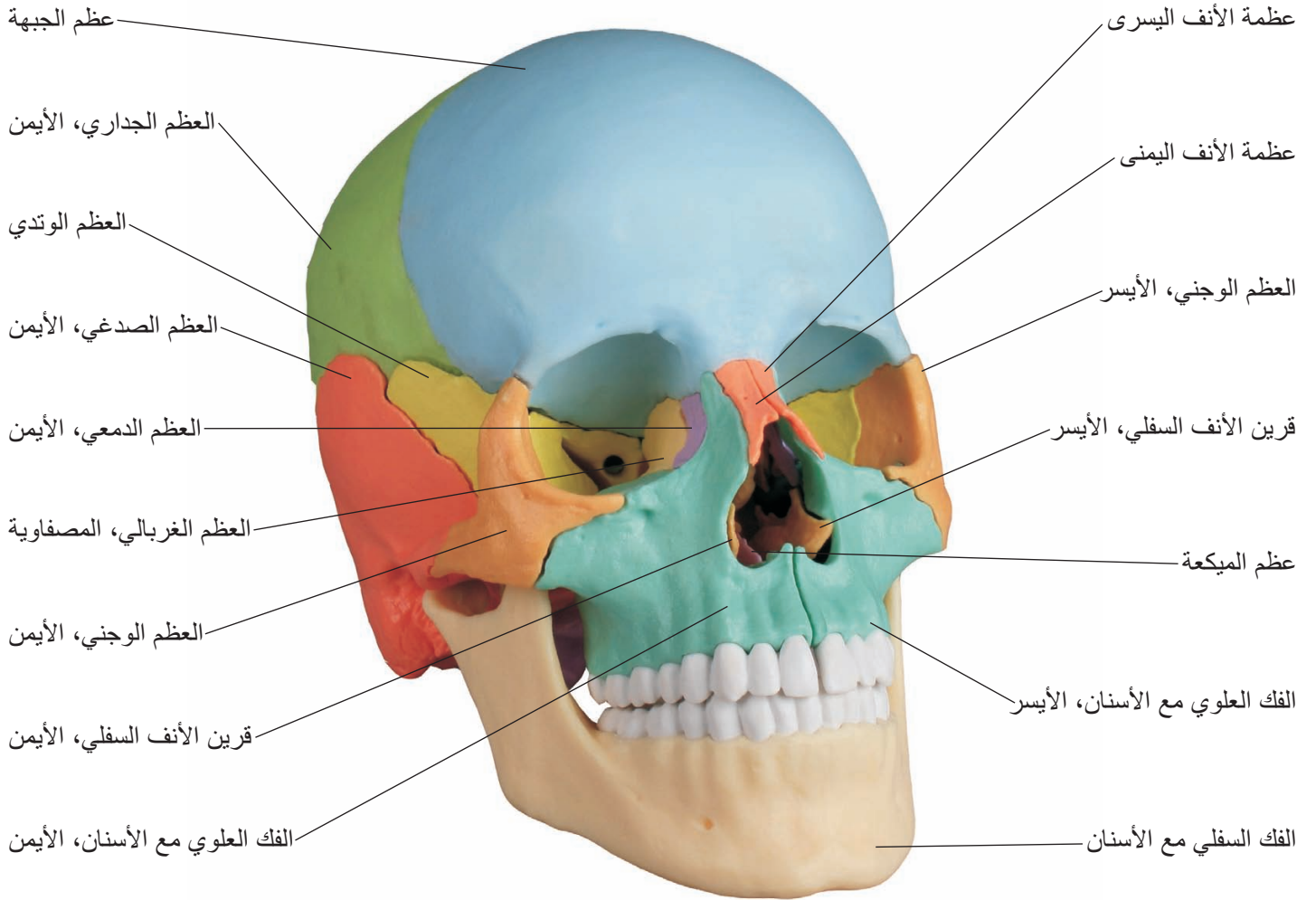

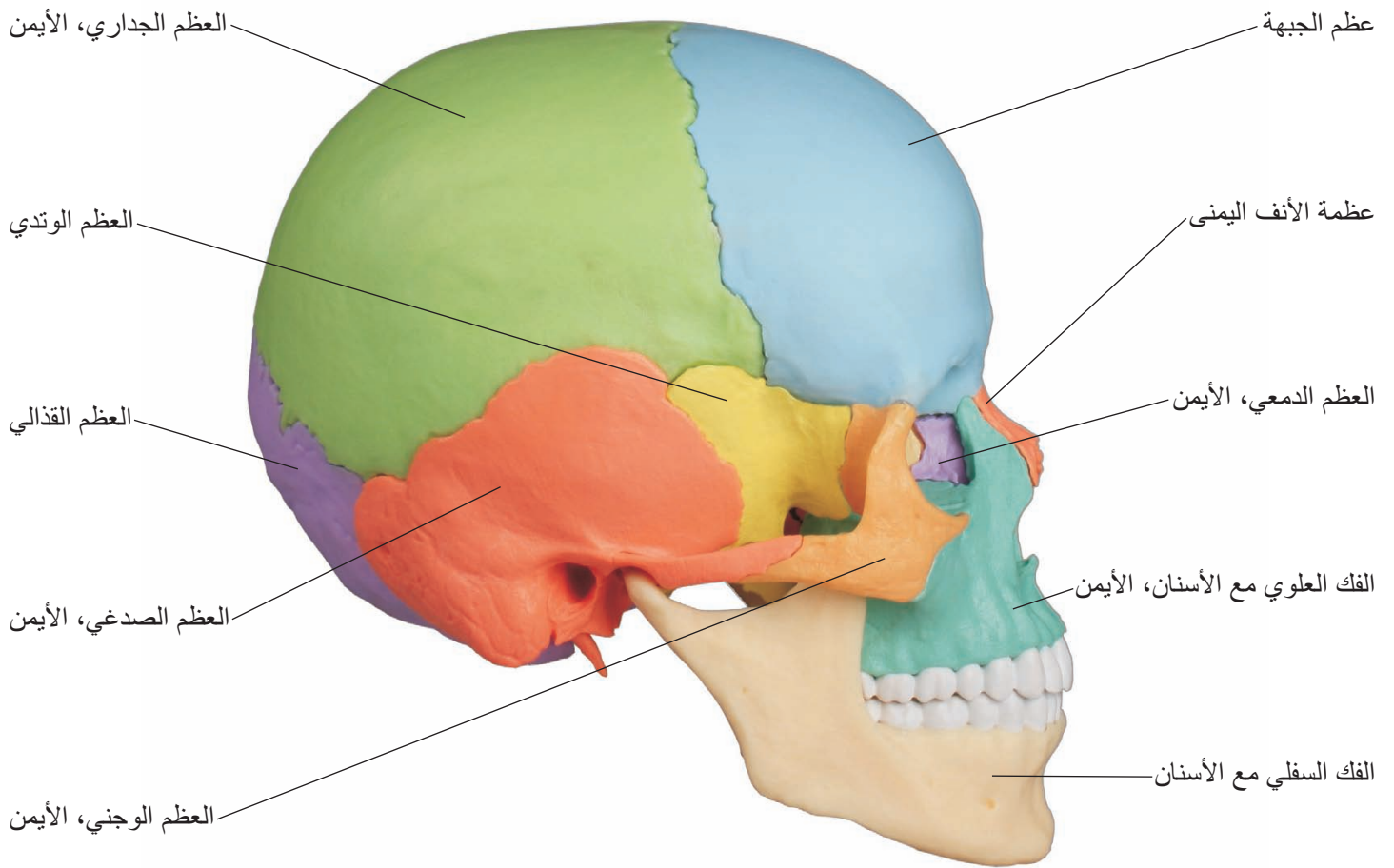

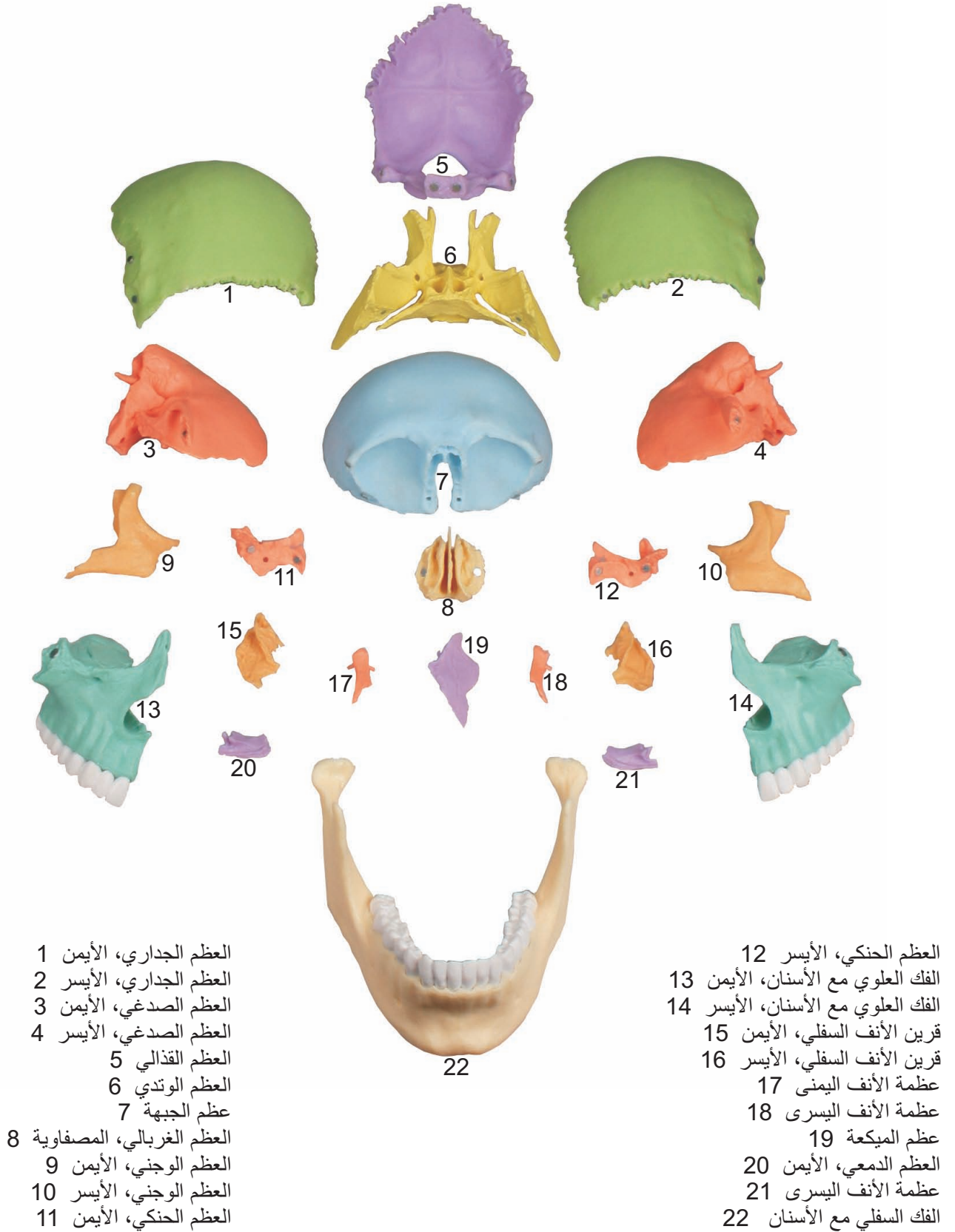

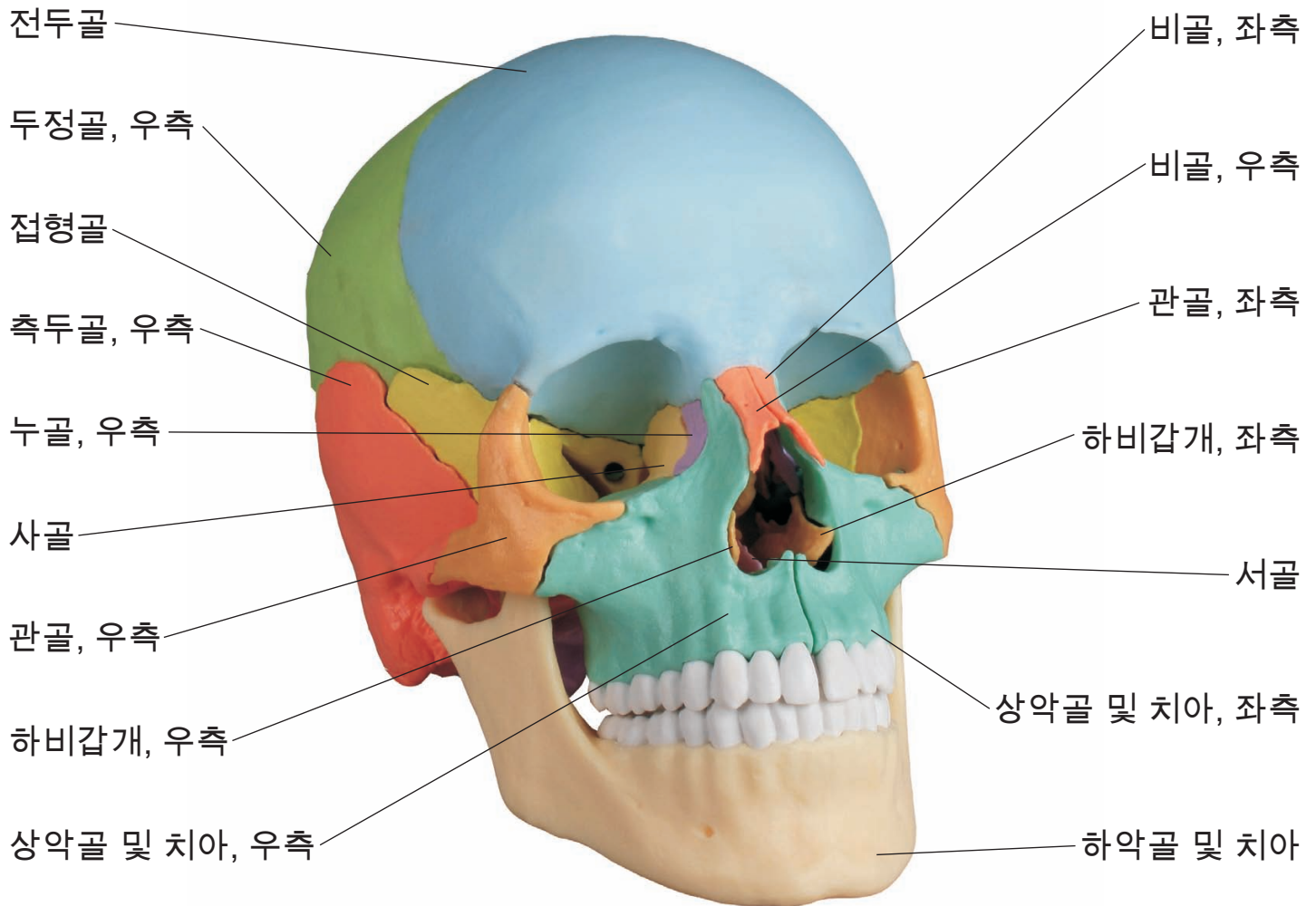

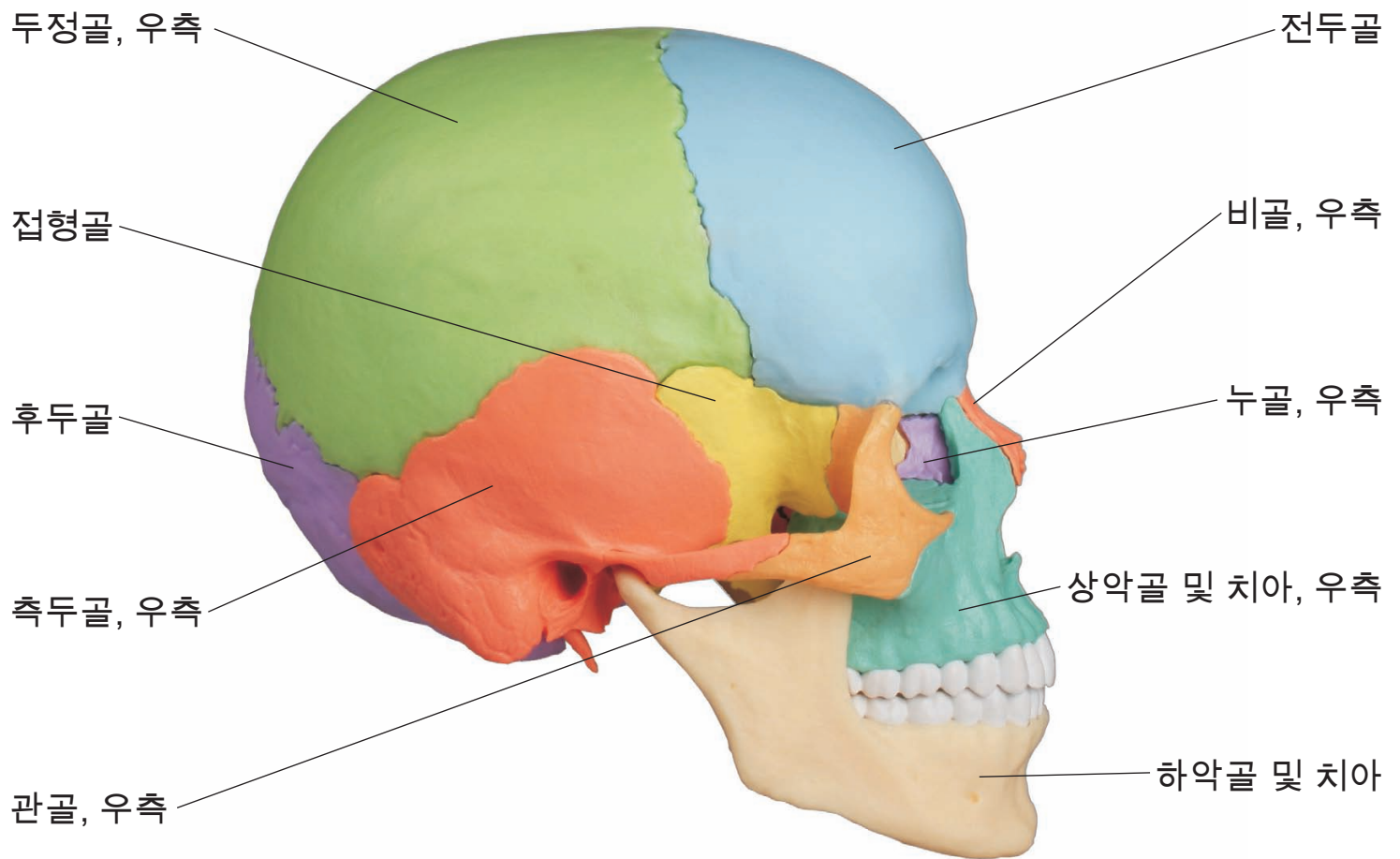

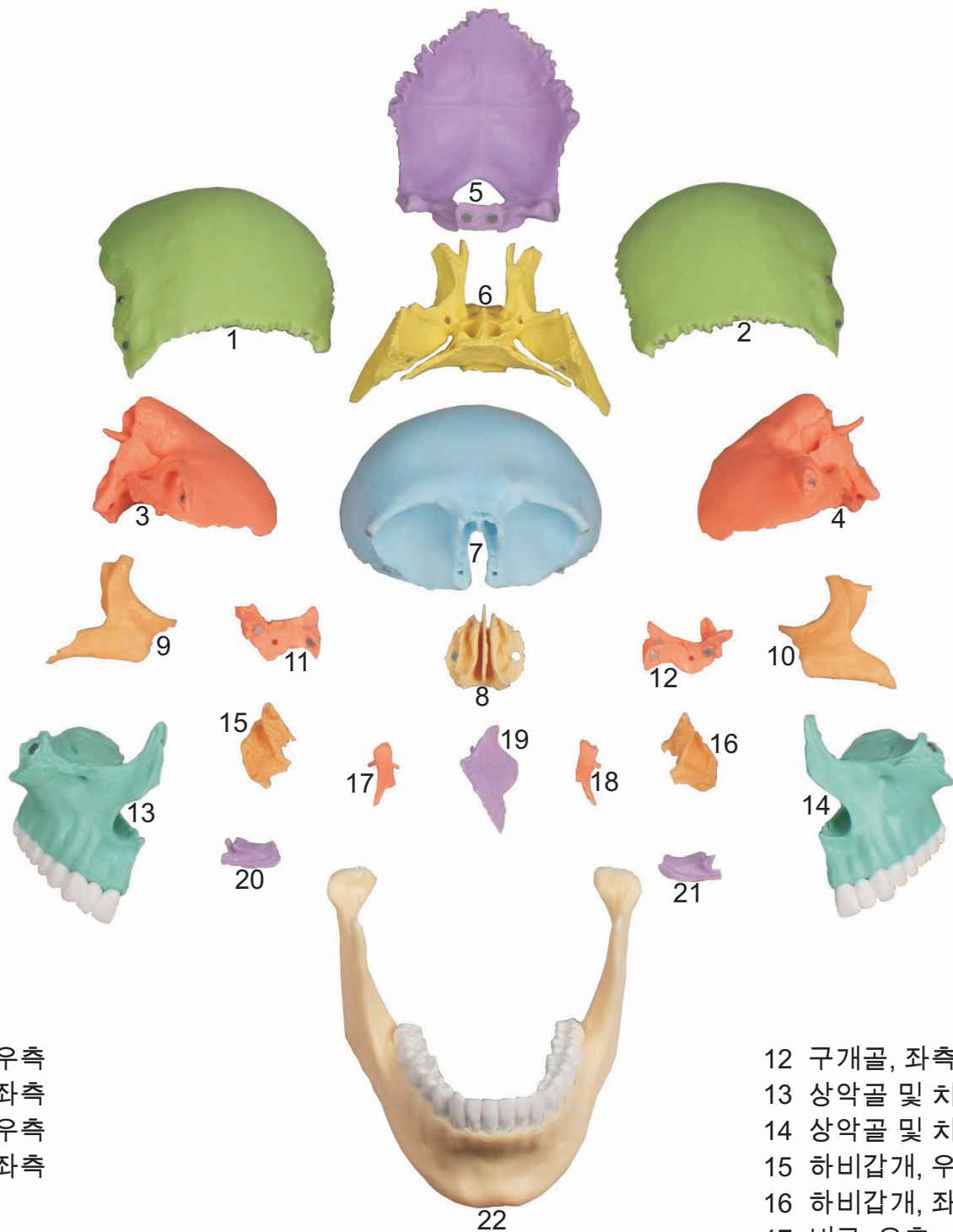

- 1 두정골, 우측
- 2 두정골, 좌측
- 3 측두골, 우측
- 4 측두골, 좌측
- 5 후두골
- 6 접형골
- 7 전두골
- 8 사골
- 9 관골, 우측
- 10 관골, 좌측
- 11 구개골, 우측

- 12 구개골, 좌측
- 13 상악골 및 치아, 우측
- 14 상악골 및 치아, 좌측
- 15 하비갑개, 우측
- 16 하비갑개, 좌측
- 17 비골, 우측
- 18 비골, 좌측
- 19 서골
- 20 누골, 우측
- 21 누골, 좌측
- 22 하악골 및 치아

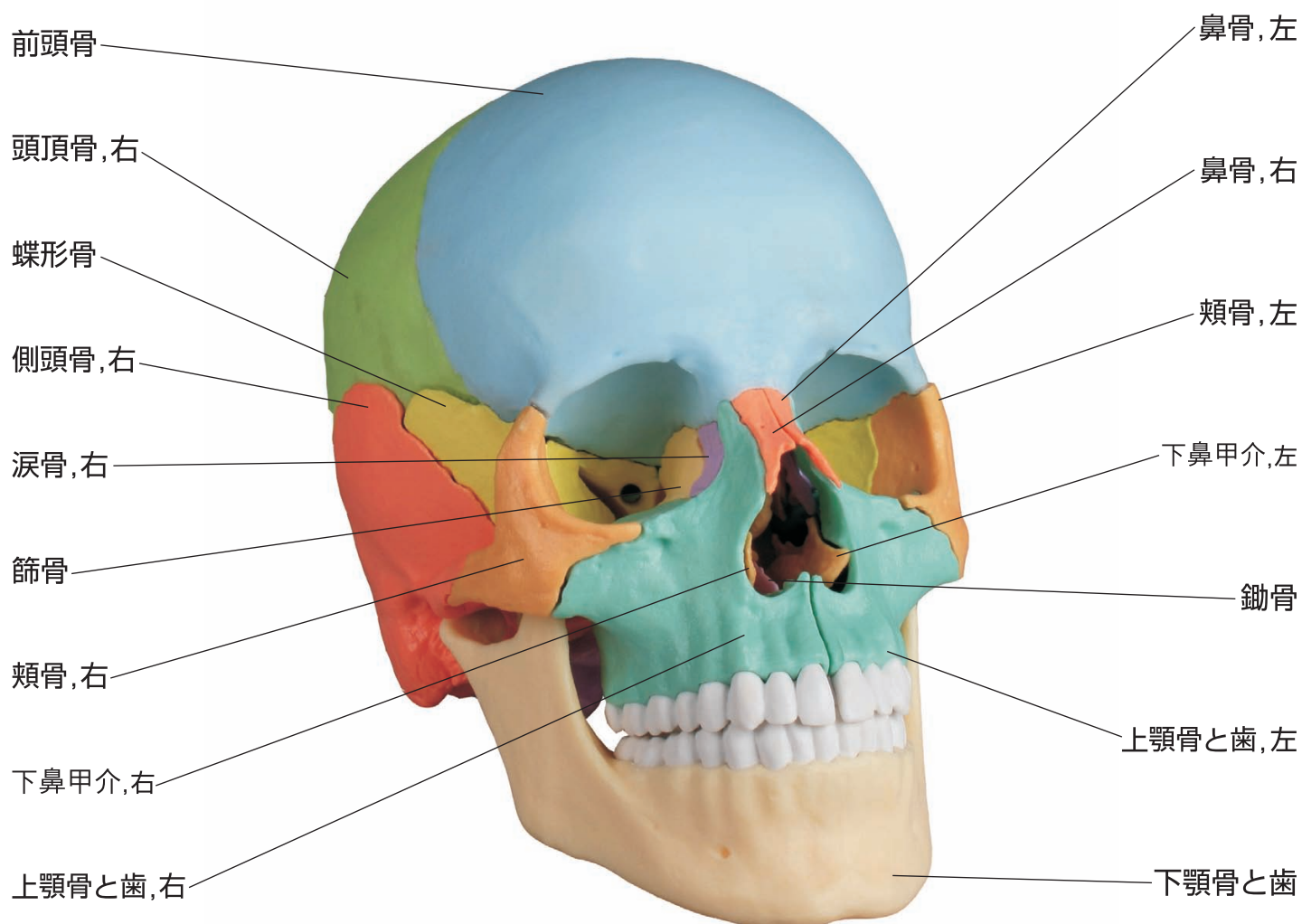

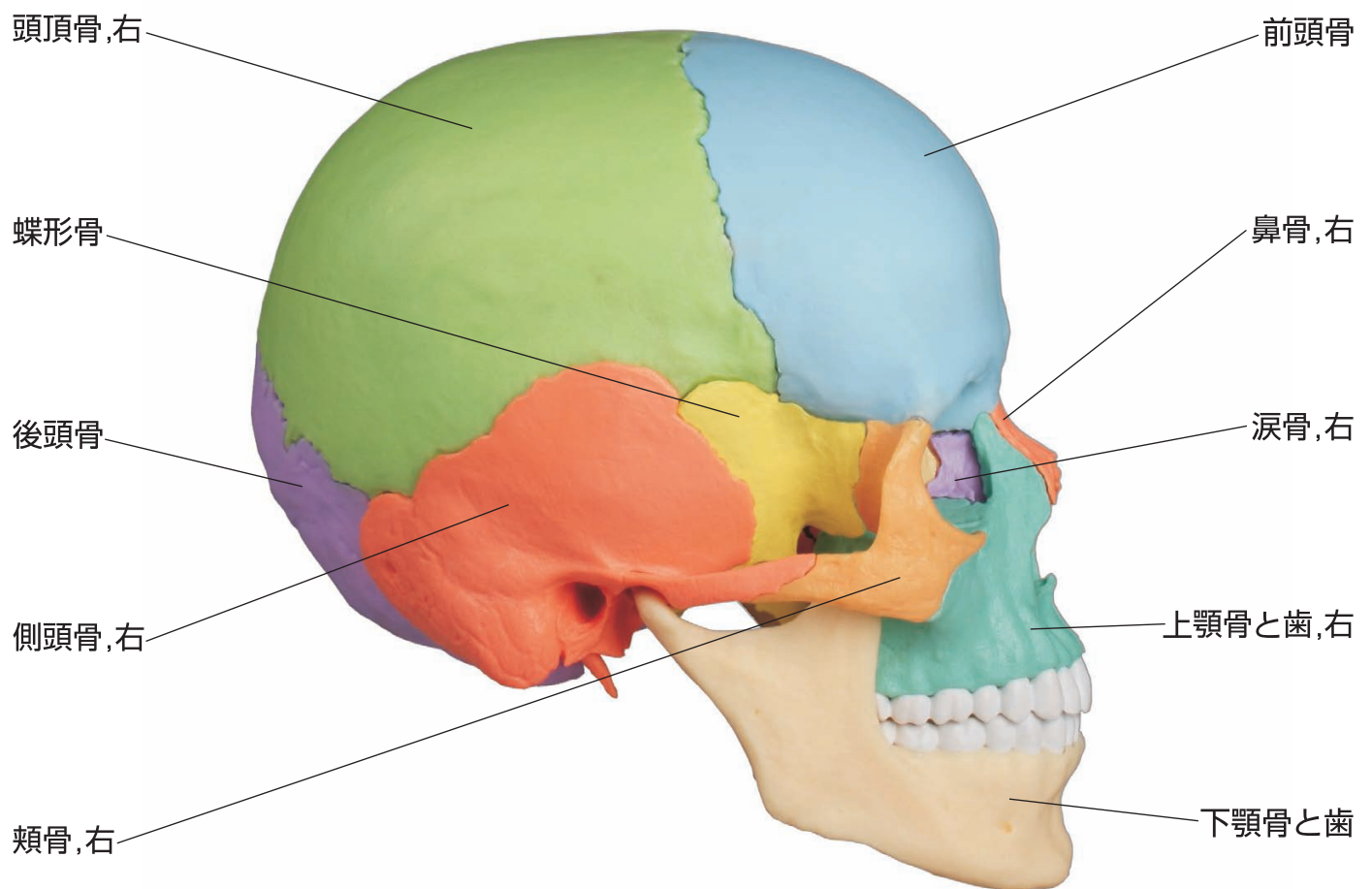

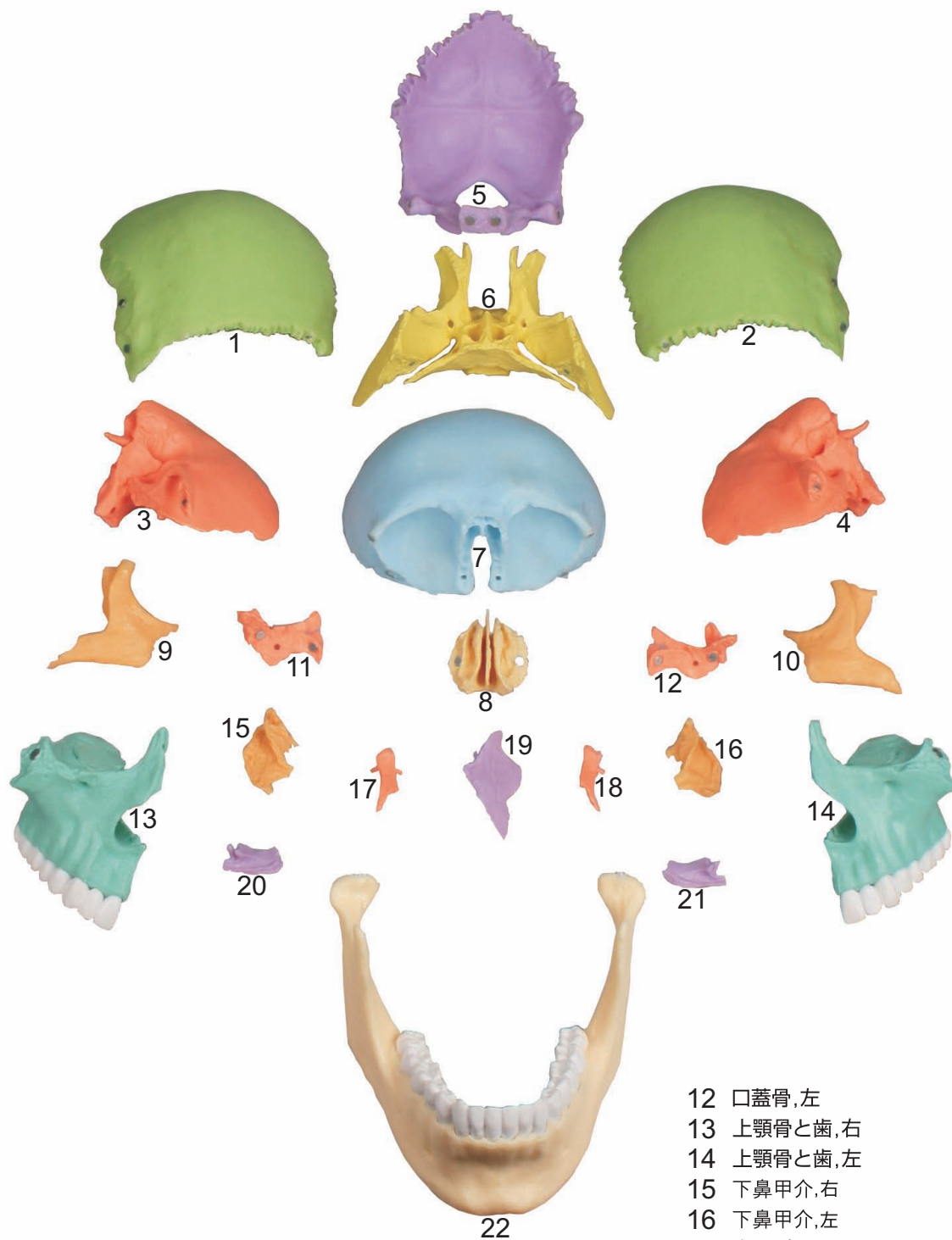

- 1 頭頂骨, 右
- 2 頭頂骨, 左
- 3 側頭骨, 右
- 4 側頭骨, 左
- 5 後頭骨
- 6 蝶形骨
- 7 前頭骨
- 8 篩骨
- 9 頬骨, 右
- 10 頬骨, 左
- 11 口蓋骨, 右

- 12 口蓋骨, 左
- 13 上顎骨と歯, 右
- 14 上顎骨と歯, 左
- 15 下鼻甲介, 右
- 16 下鼻甲介, 左
- 17 鼻骨, 右
- 18 鼻骨, 左
- 19 鋤骨
- 20 涙骨, 右
- 21 涙骨, 左
- 22 下顎骨と歯



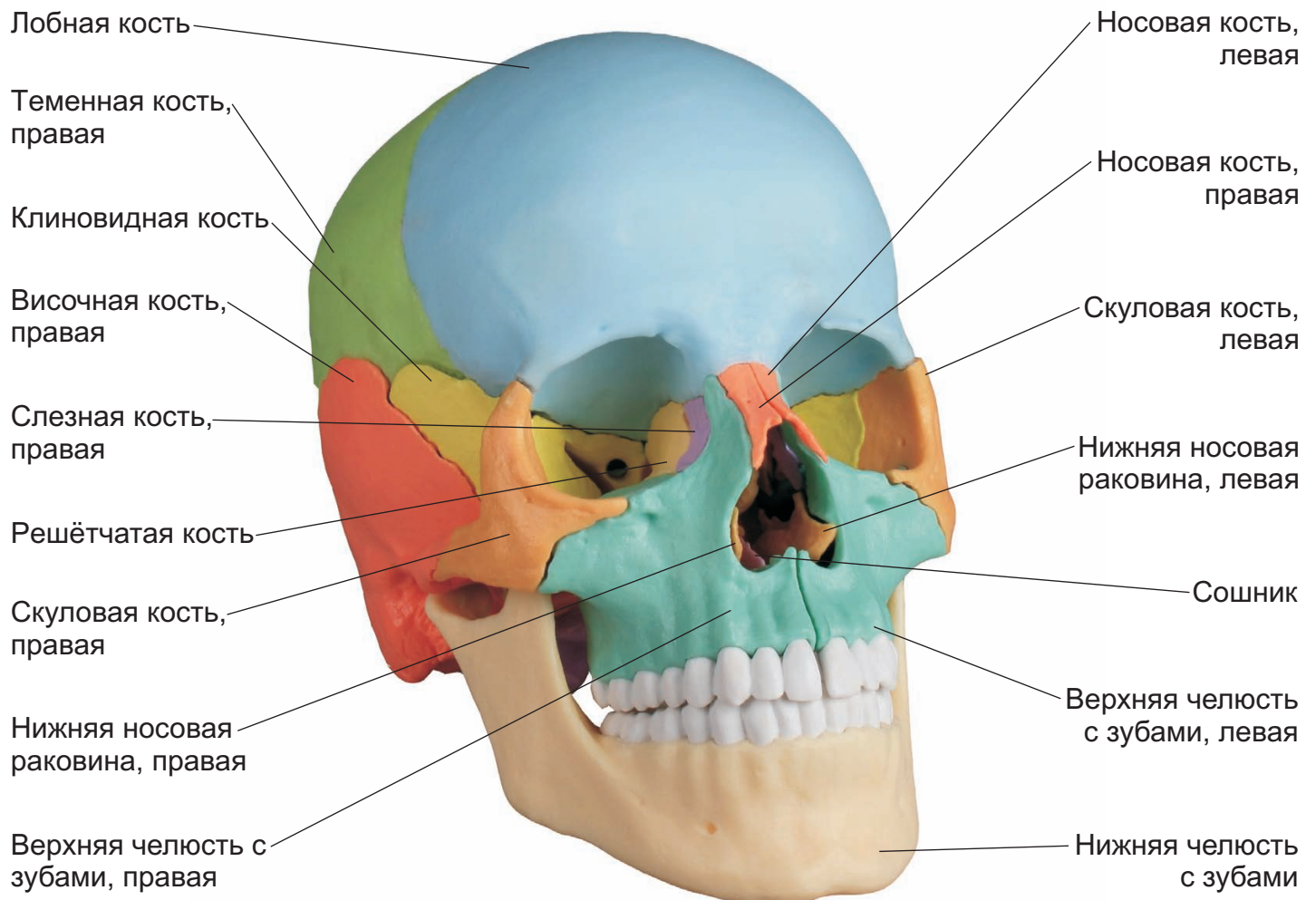

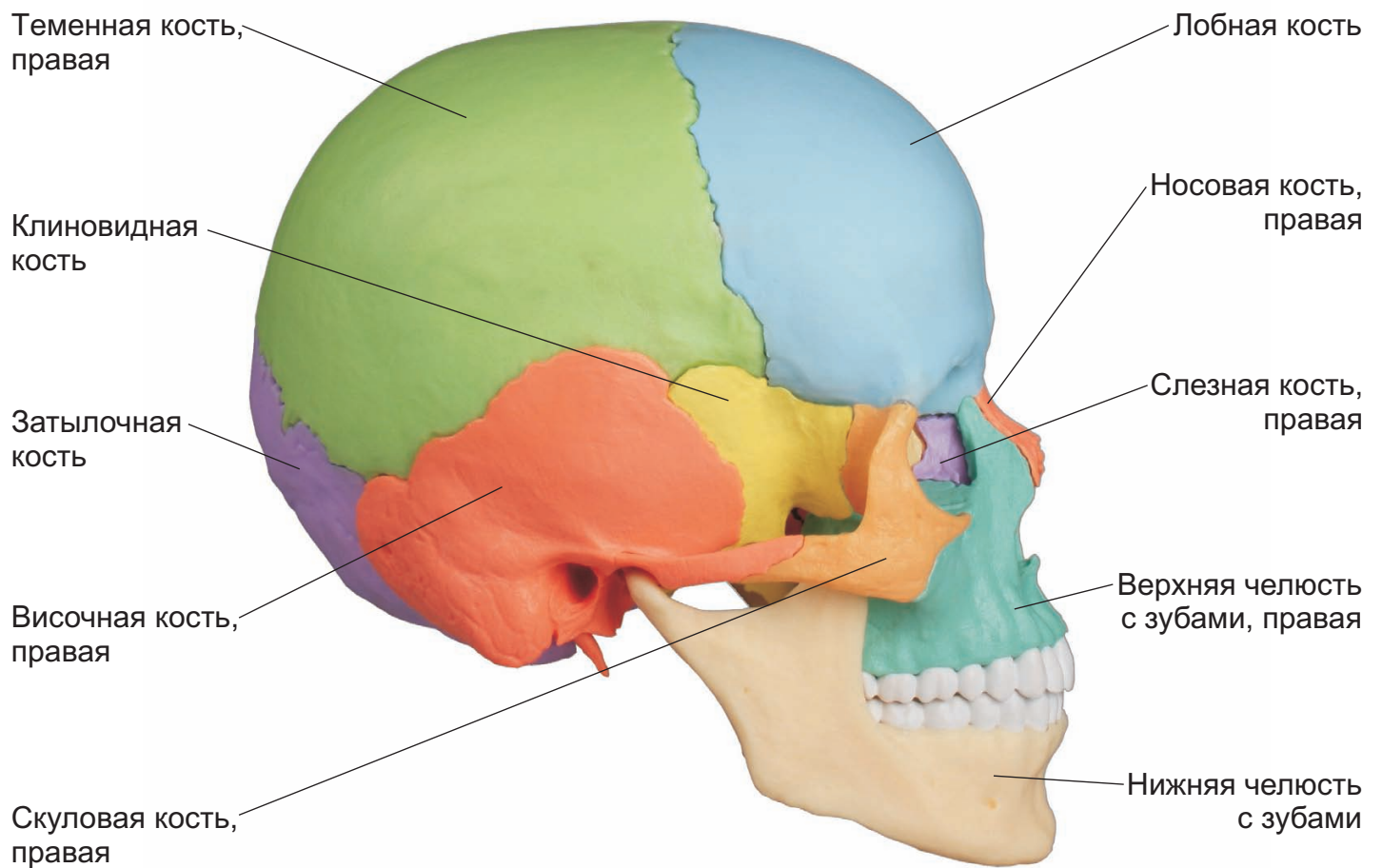

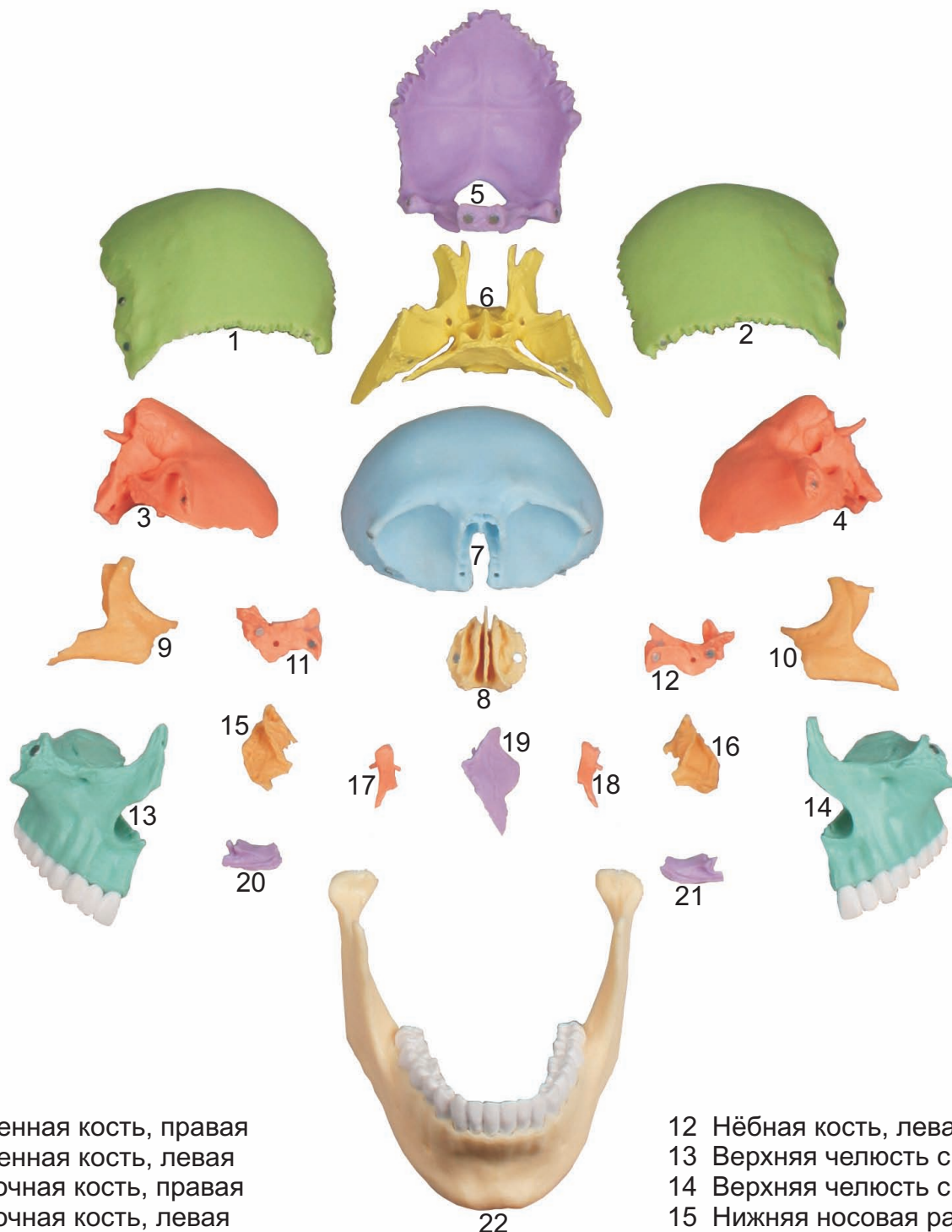

- 1 Теменная кость, правая
- 2 Теменная кость, левая
- 3 Височная кость, правая
- 4 Височная кость, левая
- 5 Затылочная кость
- 6 Клиновидная кость
- 7 Лобная кость
- 8 Решётчатая кость
- 9 Скуловая кость, правая
- 10 Скуловая кость, левая
- 11 Нёбная кость, правая

- 12 Нёбная кость, левая
- 13 Верхняя челюсть с зубами, правая
- 14 Верхняя челюсть с зубами, левая
- 15 Нижняя носовая раковина, правая
- 16 Нижняя носовая раковина, левая
- 17 Носовая кость, правая
- 18 Носовая кость, левая
- 19 Сошник
- 20 Слезная кость, правая
- 21 Слезная кость, левая
- 22 Нижняя челюсть с зубами

Name: _____



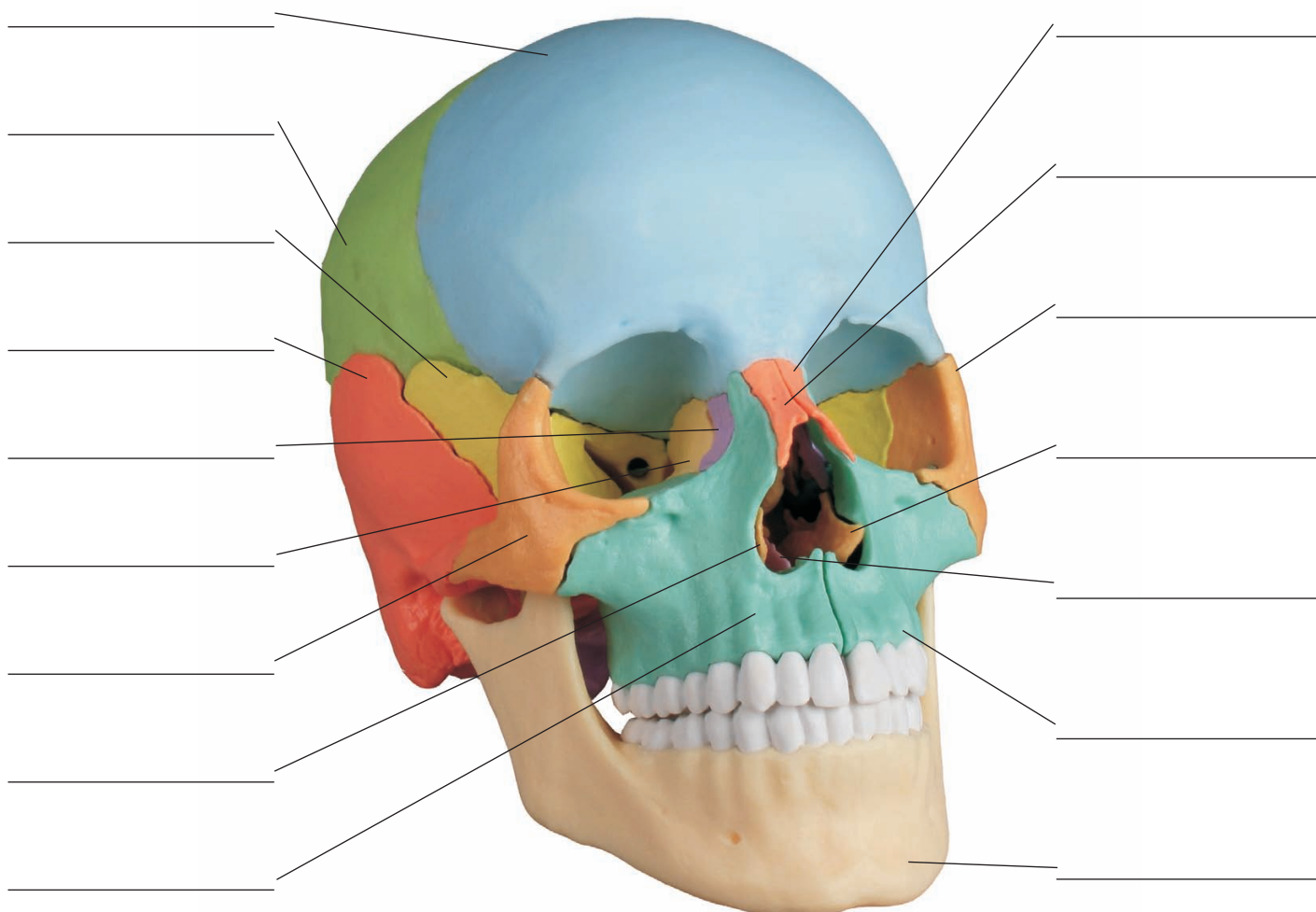

Name: _____



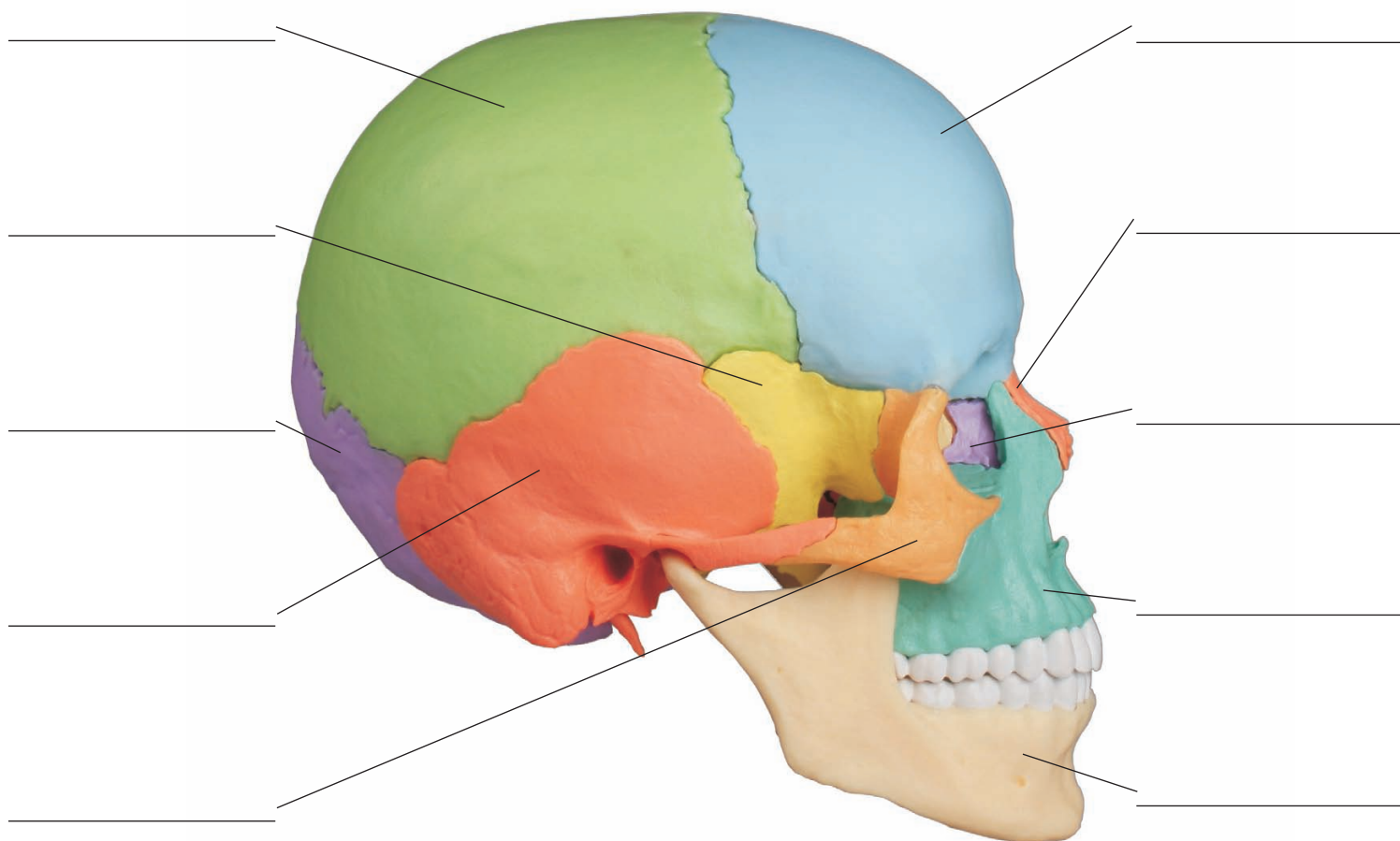

Name: _____



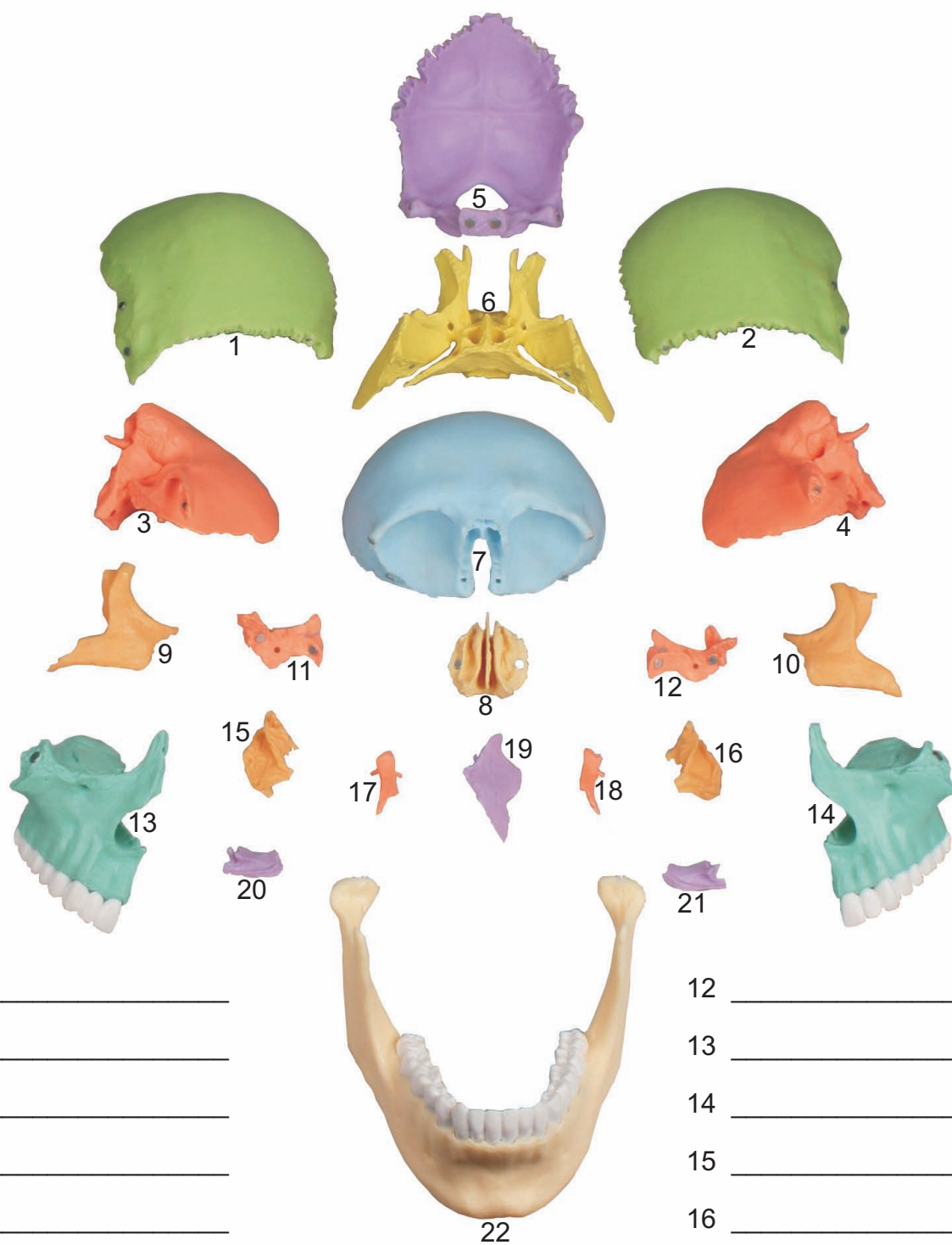

1 _____

2 _____

3 _____

4 _____

5 _____

6 _____

7 _____

8 _____

9 _____

10 _____

11 _____

12 _____

13 _____

14 _____

15 _____

16 _____

17 _____

18 _____

19 _____

20 _____

21 _____

22 _____